



## CLINICAL CASE

# Schwannoma—A Rare Subepithelial Lesion of the Colon



Sandra Barbeiro<sup>a,\*</sup>, Catarina Martins<sup>a</sup>, Cláudia Gonçalves<sup>a</sup>, Bruno Arroja<sup>a</sup>,  
Manuela Canhoto<sup>a</sup>, Filipe Silva<sup>a</sup>, Isabel Cotrim<sup>a</sup>, Cristina Amado<sup>b</sup>, Liliana Eliseu<sup>a</sup>,  
Helena Vasconcelos<sup>a</sup>

<sup>a</sup> Gastroenterology Department, Centro Hospitalar de Leiria, Leiria, Portugal

<sup>b</sup> Pathology Department, Centro Hospitalar de Leiria, Leiria, Portugal

Received 4 November 2014; accepted 28 January 2015

### KEYWORDS

Colon;  
Endosonography;  
Immunohistochemistry;  
Neurilemmoma

### PALAVRAS-CHAVE

Cólon;  
Endossonografia;  
Imunohistoquímica;  
Neurilemoma

**Abstract** Schwannoma is a benign tumor arising from Schwann cells that form the neural sheath. Primary schwannoma of the colon is rare and a few cases have been reported. We report a case of schwannoma of the colon and present the differential diagnosis that must be considered in the evaluation of colonic subepithelial lesions.

© 2015 Sociedade Portuguesa de Gastrenterologia. Published by Elsevier España, S.L.U. This is an open access article under the CC BY-NC-ND license (<http://creativecommons.org/licenses/by-nc-nd/4.0/>).

### Schwannoma - Uma Lesão Subepitelial Rara no Cólon

**Resumo** O schwannoma é um tumor benigno com origem nas células de Schwann que formam as bainhas nervosas. O schwannoma primário do cólon é uma lesão rara e poucos casos foram descritos. Apresenta-se o caso de um schwannoma do cólon e faz-se referência aos diagnósticos diferenciais que devem ser considerados na avaliação das lesões subepiteliais do cólon.

© 2015 Sociedade Portuguesa de Gastrenterologia. Publicado por Elsevier España, S.L.U. Este é um artigo Open Access sob a licença de CC BY-NC-ND (<http://creativecommons.org/licenses/by-nc-nd/4.0/>).

## 1. Introduction

Subepithelial lesions represent abnormal growing tissue underneath the normal mucosa of the gastrointestinal (GI) tract. The term 'submucosal lesion' is often recognized and used as synonymous. However, it is inappropriate and should

\* Corresponding author.

E-mail addresses: sandrabarbeiro@gmail.com (S. Barbeiro).

be avoided, because many of these lesions do not arise from the submucosa.<sup>1</sup> Subepithelial lesions may arise from any layer of the GI tract wall (intramural growth) and should be distinguished from subepithelial-like lesions that have origin in neighboring tissue.<sup>2,3</sup> They are more frequent in upper GI tract and are usually asymptomatic.<sup>1,4</sup> The diagnosis is mainly incidental during endoscopic or radiologic examinations.<sup>4</sup>

Schwannomas of GI tract are subepithelial lesions arising from GI autonomic nerves that are uncommonly found and are very rarely seen in the colon.<sup>2,6</sup> Despite the unspecific appearance at endoscopic and radiologic exams, it is important to differentiate these from another subepithelial and subepithelial-like lesions.<sup>3,7</sup>

We report a case of schwannoma of the colon that was confirmed by pathology after surgery.

## 2. Clinical case

A 49-year-old female was admitted to the Gastroenterology department for an elective colonoscopy. The patient had left-sided ulcerative colitis in clinic remission (S0, Montréal classification of disease activity). There was no family history of colonic tumors or neurofibromatosis. On colonoscopy, a subepithelial mass (3.0 cm-sized) with normal overlying mucosa in the ascending colon was found (Fig. 1); the remaining colon was normal (ulcerative colitis in endoscopic remission). There was a report of a previous normal colonoscopy (three years ago). Abdominal examination revealed no abnormality. Contrast-enhanced abdominopelvic computed tomography showed a 2.9 cm-sized well-circumscribed mass contiguous with intestinal wall that protruded intraluminally and exhibiting homogeneous enhancement (Fig. 2). As the lesion was deeply located in intestinal wall and due to uncertainty of a definitive diagnosis, a right hemicolectomy and lymph node resection was performed. Histopathological evaluation was compatible with schwannoma. The mass was composed of benign

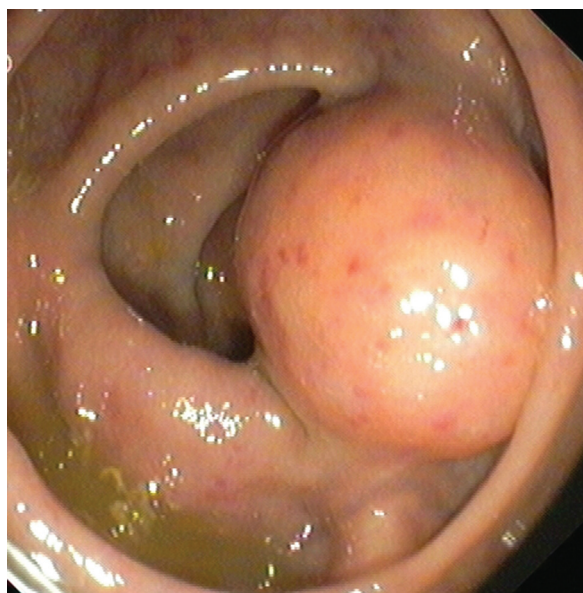

**Figure 1** Colonoscopic findings showing subepithelial lesion with normal overlying mucosa.

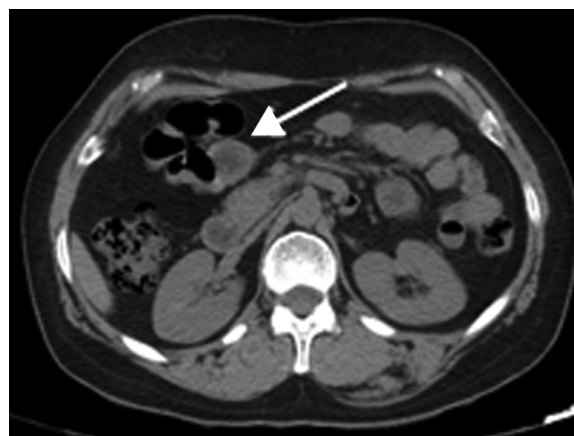

**Figure 2** Computed tomography scan showed a well-defined homogeneously enhancing subepithelial mass in the wall of the ascending colon (arrow).

spindle cells arranged in bundles, with dense distribution of nucleus forming palisades in dense fibrillar stroma and mitotic count was low (Fig. 3). Immunostaining revealed strong positivity for S100; muscle markers, vimentin, CD34 and KIT (CD117) were negative (Fig. 4). The lymph nodes were normal. The patient's postoperative evolution was uneventful.

## 3. Discussion

Schwannomas or neurilemmomas are uncommon GI autonomic nerve tumors arising from Schwann cells of the neural sheath and may occur anywhere in the body.<sup>6</sup> The GI tract involvement is rare (0.1% of benign tumors), and solitary schwannomas of the colon are even rarer.<sup>8</sup> In the GI wall, they may present as subepithelial lesions with origin in the Auerbach's or Meissner's nerve plexus, in the *muscularis propria* (4th layer) and in submucosal (3rd layer), respectively.<sup>1,8</sup> Differential diagnosis that must be considered in the evaluation of colonic subepithelial lesions is shown in Table 1.<sup>3,7,9</sup>

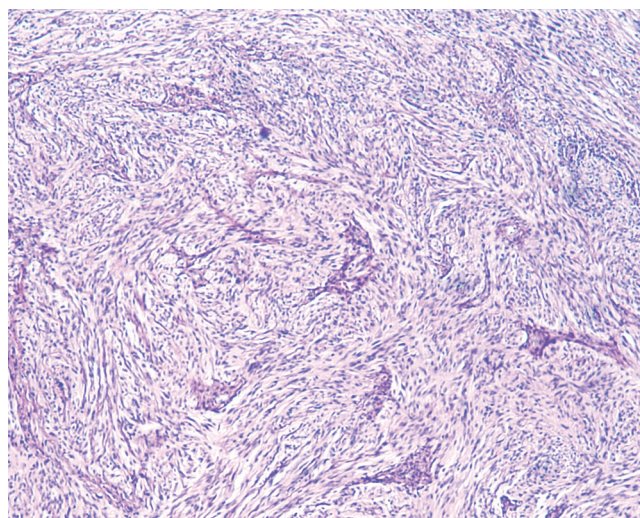

**Figure 3** Histological examination revealed spindle cells arranged in bundles, with dense distribution of nucleus forming palisades in dense fibrillar stroma (hematoxylin & eosin, 40 $\times$ ).

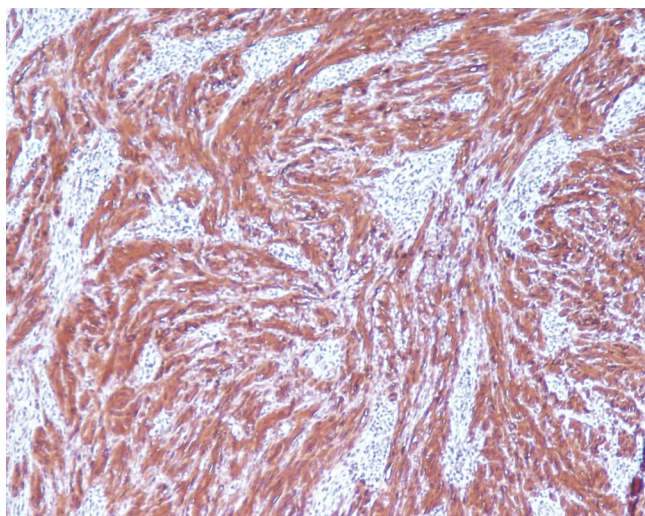

**Figure 4** Immunohistochemistry staining shows a diffuse cytoplasmic immunoreactivity for S-100 protein (100 $\times$ ).

Schwannomas are mesenchymal tumors, which can be classified in three types: gastrointestinal stromal tumors (GISTs), leiomyoma, and schwannoma. GISTs are the most common GI mesenchymal tumors.<sup>1</sup> The GI schwannoma to GISTs ratio is approximately 1:50–100.<sup>10</sup>

Schwannomas are usually asymptomatic and diagnosed as incidental findings during diagnostic procedures, surgery or autopsy. Symptoms, when present, are nonspecific and similar to those caused by other intestinal tumors: abdominal pain, altered bowel habits, obstruction, hemorrhage, intussusception or systemic symptoms.<sup>6,8</sup> There is a rare association of Schwannomas with neurofibromatosis and adrenal ganglioneuroma.<sup>8</sup>

At endoscopy, schwannomas appear as a wide-based sessile lesion with a gradually sloping contour and normal overlying mucosa. Nevertheless, it can be pedunculated and ulcerated.<sup>6,11</sup> Computed tomography and magnetic resonance imaging do not provide additional information for the distinction from other mesenchymal tumors of the GI tract and lesions smaller than 10 mm may not be detected.<sup>9</sup>

Endoscopic ultrasonography (EUS) is considered to be the best imaging procedure to characterize subepithelial GI lesions.<sup>5</sup> EUS has high sensitivity but low specificity in identifying the location (intramural or extramural) of subepithelial lesions. It can also provide detailed information about intestinal wall structure or adjacent organs, samples for cytologic or histologic analysis and discrimination between benign and malignant lesions.<sup>1,5</sup>

The colonic EUS is usually performed with electronic radial echoendoscopes or ultrasonic miniprobe under colonoscopy.<sup>4</sup> Only the electronic linear echoendoscopes enables ultrasound-guided fine-needle aspiration. The progression with electronic radial or linear echoendoscopes is limited, but may be possible with guide wire and overtube.<sup>4,12</sup> Despite ultrasonic miniprobe under colonoscopy being useful in the characterization of any lesion in the colon (mainly the proximal ones), it does not allow ultrasound-guided fine-needle aspiration.<sup>4,13</sup> In the rectum, radial or linear inflexible echoendoscopes may be used.<sup>4</sup> In EUS, Schwannomas usually arise from 4th (or 3rd layer), leiomyomas from the 4th (or 2nd) and GISTs from the 4th (or 2nd, 3rd, 5th). Ultrasonographic characteristics are similar: hypoechoic, round or oval, well demarcated lesions.<sup>1,5</sup> Differentiation between leiomyomas, schwannomas and GISTs is extremely difficult by imaging modalities, even EUS.<sup>1</sup> Recent study shows difference in echogenicities of mesenchymal tumors: GISTs and schwannomas may have a marginal hypoechoic halo which is not found in

**Table 1** Subepithelial and subepithelial-like lesions of the colon and rectum.<sup>1,3,5,7,9</sup>

	Subepithelial and subepithelial-like lesions	
	Benign	Malignant
Subepithelial	Cystic lesions Granular cell tumor* Hematoma Leiomyoma	Leiomyosarcoma Gastrointestinal Kaposi's sarcoma Metastases (breast cancer, melanoma and lung cancer)
	Lipoma Lymphangioma Lymphoid polyps and hyperplasia Neurofibromas (Neurofibromatosis type 1 or Von Recklinghausen Disease) Pneumatosis cystoides coli Schwannoma* Vascular lesions (hemangiomas, internal hemorrhoids, rectal varices, and venous malformations)	Gastrointestinal stromal tumor Neuroendocrine tumor/Carcinoid tumor Lymphoma
Subepithelial-like lesions	Endometriosis Extrinsic impression	Direct invasion by extracolonic tumor Peritoneal carcinomatosis Appendiceal tumor

\* Rare reports of malignancy.



**Table 2** Characteristics of lower gastrointestinal subepithelial lesions at EUS.<sup>1,5</sup>

Subepithelial lesions	Eus layer	Eus appearance
Cystic lesions	3rd	Anechoic, compressible, round or oval (3rd or 5th layer are suggestive of duplication cyst)
Gastrointestinal stromal tumor	4th (2nd)	Hypoechoic, round (large tumors > 4 cm, homogeneous, irregular border, cystic areas of echogenic foci: borderline or malignant)
Granular cell tumor	2nd, 3rd, 4th	Hypoechoic, oval, heterogeneous,
Leiomyoma	4th, 2nd	Hypoechoic, round or oval, well demarcated
Leiomyosarcoma	4th, 2nd	Hypoechoic, heterogeneous, irregular extraluminal border or invasiveness of the neighboring organs
Lipoma	3rd	Hyperechoic, smooth margins
Lymphangioma	3rd	Septated cystic mass
Lymphoma	2nd, 3rd, 4th	Hypoechoic
Metastases	1st–5th or all	Hypoechoic, heterogeneous, irregular margin
Carcinoid tumor	2nd, 3rd	Hypoechoic
Schwannoma	4th, 3rd	Hypoechoic, round or oval, well demarcated
Vascular lesions (hemangiomas/varices)	3rd	(Multiple cystic mass/anechoic serpiginous structures; Doppler positive)

leiomyomas.<sup>14</sup> EUS imaging alone is insufficient to accurately diagnose 3rd and 4th layer hypoechoic masses and still will not differentiate a schwannoma from other mesenchymal tumors of the GI tract.<sup>6,15</sup>

EUS can recognize characteristics suggestive of malignancy, like tumor size of more than 4 cm, irregular borders, echogenic foci, cystic spaces, ulcerated mucosae, lymph nodes and exophytic growth.<sup>4</sup> Characteristics of lower GI subepithelial lesions at EUS are shown in Table 2.

Although EUS can suggest the diagnosis, it cannot replace histopathologic classification.<sup>15</sup> Limitations of conventional imaging and lack of sufficient biopsy material in endoscopy usually make an accurate diagnosis prior to surgical intervention difficult.<sup>1,11</sup> EUS can provide adequate tissue samples for diagnostic purposes using EUS-guided fine needle aspiration technique and EUS-guided trucut biopsy.<sup>15</sup>

Histopathological examination and immunohistochemical studies allow definitive diagnosis. Schwannoma tumors show spindle cells arranged in bundles, with dense distribution of nucleus forming palisades in dense fibrillar stroma. Cells have positive immunoreactivity to the S-100 protein and were negative for CD34, KIT, desmin, cytokeratins (AE1/AE3), and chromogranin.<sup>1,2</sup> GISTs tumors are KIT positive and leiomyoma demonstrate  $\alpha$ -smooth muscle actin, desmin protein but not KIT expression.<sup>1</sup>

EUS is recommended for subepithelial lesions more than 1 cm in diameter. For hypoechoic lesions less than 3 cm in diameter, histologic evaluation is recommended. However, when GISTs are suspected (hypoechoic, 3rd and 4th layer masses) and the lesions are small (less than 3 cm), periodic endoscopic, EUS follow-up or surgical resection are recommended. Surgery is recommended for subepithelial lesions more than 3 cm.<sup>1</sup>

Recent techniques for endoscopic resection have been proven useful in subepithelial lesions treatment (especially those arising from mucosal and submucosal layers), including endoscopic mucosal resection, endoscopic band ligation, endoscopic submucosal dissection, endoscopic submucosal enucleation, endoscopic full-thickness resection

and endoscopic submucosal tunneling dissection. These techniques have also been proven feasible and useful in selected cases, but not without increasing risk for hemorrhage and perforation.<sup>4</sup> It usually requires highly skillful manipulation by experienced specialists and relatively longer procedure times.<sup>4</sup>

Although schwannomas were considered benign, they may recur locally if excision is incomplete. Malignant transformation has been occasionally reported.<sup>6</sup> Tumor size greater than 5 cm and mitotic activity rate of more than 5 mitoses per 50 high-power field tend to be associated with more aggressive behavior.<sup>2</sup> Standard treatment for schwannomas is complete surgical resection.<sup>6,11</sup> Lymph node resection is not recommended, because the risk of malignant change is low.<sup>6</sup>

The surgical option adopted in the present case is controversial and not the consensual strategy. Decision toward surgery was made because of the possibility of a malignant lesion (near 3 cm) and EUS was not available.

## Conflicts of interest

The authors have no conflicts of interest to declare.

## Funding

None.

## References

1. Sakamoto H, Kitano M, Kudo M. Diagnosis of subepithelial tumors in the upper gastrointestinal tract by endoscopic ultrasonography. *World J Radiol.* 2010;2:289–97.
2. Nonose R, Lahan AY, Valenciano JS, Martinez CAR. Schwannoma of the colon. *Case Rep Gastroenterol.* 2009;3:293–9.
3. Pickhardt PJ, Kim DH, Menias CO, Gopal DV, Arluk GM, Heise CP. Evaluation of submucosal lesions of the large intestine: part 1. Neoplasms. *Radiographics.* 2007;27:1681–92.

4. Pereira E. Lesões subepiteliais do cólon e recto – valor da ecoendoscopia. *J Port Gastreenterol.* 2010;17:52–3.
5. Guo J, Liu Z, Sun S, Wang S, Ge N, Liu X, et al. Endosonography-assisted diagnosis and therapy of gastrointestinal submucosal tumors. *Endosc Ultrasound.* 2013;2:125–33.
6. Kim HJ, Kim CH, Lim SW, Huh JW, Kim YJ, Kim HR. Schwannoma of ascending colon treated by laparoscopic right hemicolectomy. *World J Surg Oncol.* 2012;10:81.
7. Pickhardt PJ, Kim DH, Menias CO, Gopal DV, Arluk GM, Heise CP. Evaluation of submucosal lesions of the large intestine: part 2. Nonneoplasms causes. *Radiographics.* 2007;27:1693–703.
8. Mulchandani MH, Chattopadhyay D, Obafunwa J, Joypaul V. Gastrointestinal autonomic nerve tumours – report of a case and review of literature. *World J Surg Onc.* 2005;3:46.
9. Ponsaing LG, Kiss K, Loft A, Jensen LI, Hansen MB. Diagnostic procedures for submucosal tumors in the gastrointestinal tract. *World J Gastroenterol.* 2007;13:3301–10.
10. Hoda KM, Rodriguez SA, Faigel DO. EUS-guided sampling of suspected GI stromal tumors. *Gastrointest Endosc.* 2009;69:1218–23.
11. Park KJ, Kim KH, Roh YH, Kim SH, Lee JH, Rha SH, et al. Isolated primary schwannoma arising on the colon: report of two cases and review of the literature. *J Korean Surg Soc.* 2011;80:367–72.
12. Sasaki Y, Niwa Y, Hirooka Y, Ohmiya N, Itoh A, Ando N, et al. The use of endoscopic ultrasound-guided fine-needle aspiration for investigation of submucosal and extrinsic masses of the colon and rectum. *Endoscopy.* 2005;37:154–60.
13. Zhou P-H, Yao L-Q, Zhong Y-S, He GJ, Xu MD, Qin XY. Role of endoscopic miniprobe ultrasonography in diagnosis of submucosal tumor of large intestine. *World J Gastroenterol.* 2004;10:2444–6.
14. Okai T, Minamoto T, Ohtsubo K, Minato H, Kurumaya H, Oda Y, et al. Endosonographic evaluation of c-kit-positive gastrointestinal stromal tumor. *Abdom Imaging.* 2003;28:301–7.
15. Hwang JH, Saunders MD, Rulyak SJ, Shaw S, Nietsch H, Kimmey MB. A prospective study comparing endoscopy and EUS in the evaluation of GI subepithelial masses. *Gastrointest Endosc.* 2005;62:202–8.