



REVIEW ARTICLE

## Large Colorectal Lesions: Evaluation and Management



Carlos Eduardo Oliveira dos Santos<sup>a</sup>, Júlio Carlos Pereira-Lima<sup>b,\*</sup>,  
Fernanda de Quadros Onófrio<sup>b</sup>

<sup>a</sup> Gastroenterology and Endoscopy Department, Hospital Santa Casa, Bagé, RS, Brazil

<sup>b</sup> Gastroenterology and Endoscopy Department, Universidade Federal de Ciências da Saúde de Porto Alegre – UFCSPA/Santa Casa de Porto Alegre, RS, Brazil

Received 26 July 2015; accepted 4 January 2016  
Available online 23 February 2016

### KEYWORDS

Endoscopy;  
Gastrointestinal;  
Colorectal  
Neoplasms;  
Colonic Polyps

### PALAVRAS-CHAVE

Endoscopia  
Gastrointestinal;  
Neoplasias  
Colorrectais;  
Pólipos do Colon

**Abstract** In the last years, a distinctive interest has been raised on large polypoid and non-polypoid colorectal tumors, and specially on flat neoplastic lesions  $\geq 20$  mm tending to grow laterally, the so called laterally spreading tumors (LST). Real or virtual chromoendoscopy, endoscopic ultrasound or magnetic resonance should be considered for the estimation of submucosal invasion of these neoplasms. Lesions suitable for endoscopic resection are those confined to the mucosa or selected cases with submucosal invasion  $\leq 1000 \mu\text{m}$ . Polypectomy or endoscopic mucosal resection remain a first-line therapy for large colorectal neoplasms, whereas endoscopic submucosal dissection in high-volume centers or surgery should be considered for large LSTs for which en bloc resection is mandatory.

© 2016 Sociedade Portuguesa de Gastrenterologia. Published by Elsevier España, S.L.U. This is an open access article under the CC BY-NC-ND license (<http://creativecommons.org/licenses/by-nc-nd/4.0/>).

### Lesões Colorretais Grandes: Avaliação e Tratamento

**Resumo** Nos últimos anos houve um crescente interesse pelas lesões colorretais polipoides e não polipoides de grande tamanho, especialmente pelas lesões planas neoplásicas  $\geq 20$  mm que tendem a crescer lateralmente - as chamadas lesões de espraiamento lateral (LST). Para avaliar o acometimento submucoso dessas lesões, pode-se utilizar a cromoendoscopia real ou virtual, a ecoendoscopia e a ressonância magnética. A ressecção endoscópica está indicada em lesões restritas à mucosa ou em casos selecionados com invasão da submucosa  $\leq 1000 \mu\text{m}$ . A polipectomia e a ressecção endoscópica de mucosa permanecem um tratamento de primeira escolha

\* Corresponding author.

E-mail address: [jpereiralima@terra.com.br](mailto:jpereiralima@terra.com.br) (J.C. Pereira-Lima).

para lesões colorretais grandes, enquanto que as LSTs cuja ressecção em bloco é mandatória devem ser submetidas à dissecação submucosa endoscópica em centros com grande experiência na técnica ou à ressecção cirúrgica.

© 2016 Sociedade Portuguesa de Gastreenterologia. Publicado por Elsevier España, S.L.U. Este é um artigo Open Access sob uma licença CC BY-NC-ND (<http://creativecommons.org/licenses/by-nc-nd/4.0/>).

## 1. Introduction

Colorectal cancer (CRC) is a major cause of cancer-related morbidity and mortality.<sup>1</sup> It affects mainly people older than 50 years and the detection and removal of precursor colorectal lesions has enabled a significant reduction in the incidence of cancer and in the CRC-related mortality of these cases.<sup>2</sup> The characteristics of the removed lesions and its histopathology determine colonoscopy surveillance. A recent guideline<sup>3</sup> indicates shorter intervals for advanced neoplasms (adenomas  $\geq 10$  mm, villous histology or high-grade dysplasia, and cancer). In addition to these criteria, the presence of three or more adenomas and serrated polyps  $\geq 10$  mm fulfill the requirements for the high-risk group. Thus, large lesions ( $\geq 2.0$  cm) are considered high-risk neoplasms, with potential for malignancy, submucosal invasion and lymphatic involvement, being the risk of harboring carcinoma as high as 20–50%.<sup>4</sup> Lesions are called superficial when their features at endoscopy suggest that they are limited to the mucosa or submucosa. These lesions may be polypoid (sessile, pedunculated and subpedunculated) and non-polypoid (flat or depressed). Techniques for resection of these large lesions can use a diathermy loop for pedunculated or subpedunculated lesions, and the method of endoscopic mucosal resection or submucosal dissection for sessile and non-polypoid lesions.<sup>5,6</sup>

## 2. Evaluation of large colorectal lesions

According to the Paris classification,<sup>7</sup> lesions greater than 2.5 mm in height are considered polypoid; they can be measured by positioning a closed biopsy forceps next to the lesion. They are more frequent in the left colon and are classified as type 0-Is (sessile), type 0-Ip (pedunculated) and type 0-Isp (subpedunculated) (Figs. 1–2).

Non-polypoid lesions  $\geq 20$  mm in diameter are defined as laterally spreading tumors (LSTs), which are characterized by a lateral and circumferential growth in the colonic wall, with deep invasion of the submucosa occurring only at later stages, and are more commonly diagnosed at the right colon. LSTs are classified as granular (LST-G) and non-granular (LST-NG) types, according to the presence or absence of a granular surface pattern. Kudo et al.<sup>8</sup> proposed a sub-classification of LSTs, in which LST-Gs are classified as homogeneous and nodular mixed subtypes (LST-G-N), and LST-NGs are classified as flat elevated and pseudo depressed subtypes (LST-NG-PD) (Fig. 3A–C). The LST-G-N and the LST-NG-PD have a higher potential for malignancy.<sup>9</sup> The rate

of invasive carcinoma in LST-Gs is low, and most cases are considered adenomatous lesions, where the homogeneous subtype tends to be a tubular adenoma, and the nodular mixed subtype tends to have villous features.<sup>10</sup>

The British Society of Gastroenterology guidelines<sup>11</sup> suggest that the term “non-pedunculated colorectal polyp” (NPCP) is the most appropriate term to define sessile and flat lesions, so the term “large NPCP” may be used to describe NPCP  $> 2.0$  cm. This guideline considered the non-granular and granular nodular mixed subtype LST as having an increased risk for malignancy, as well as, pit patterns type V, capillary pattern Sano’s type III and NICE (NBI International Colorectal Endoscopic) type III. This guideline suggests, as already pointed out by Japanese authors,<sup>12</sup> that biopsies should be used with caution, since they can cause fibrosis in the biopsied area and thus, prevents

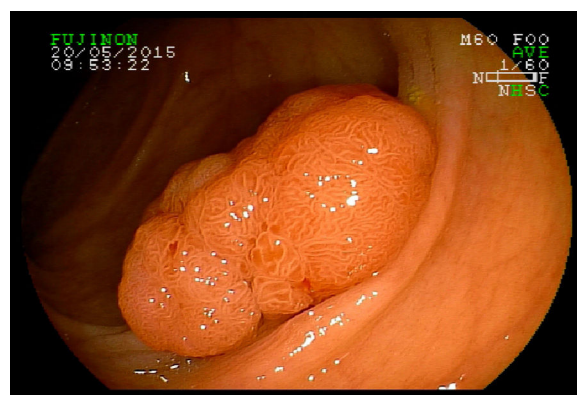

Figure 1 Polypoid lesion type 0-Is.

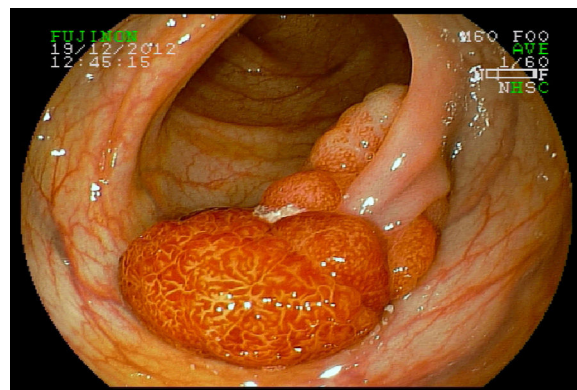

Figure 2 Polypoid lesion type 0-Ip.

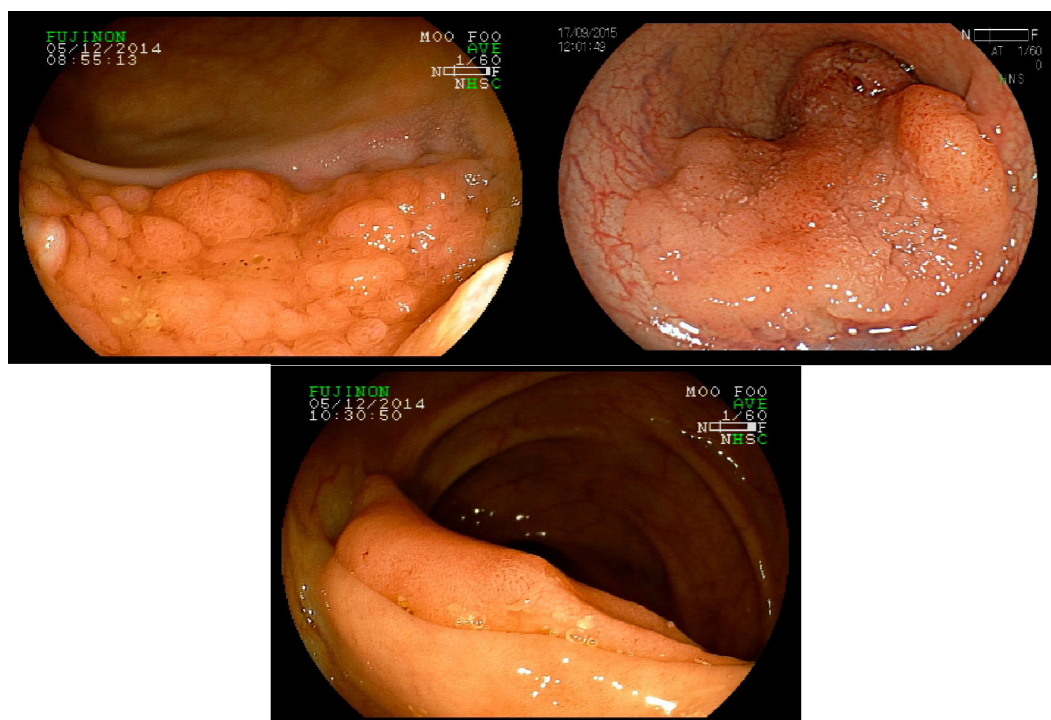

**Figure 3** (A) Granular homogeneous Laterally Spreading Tumor (LST) subtype; (B) Granular nodular-mixed LST subtype; (C) Non-granular flat elevated LST subtype.

endoscopic resection. When biopsies are necessary, they should be directed to the area exhibiting features indicative of cancer, avoiding flat areas and the lesion periphery.

With respect to early CRC it is important to distinguish the presence or absence of deep submucosal invasion. Studies have shown that pit and capillary pattern analysis using image magnification is useful in diagnosing early invasive colorectal cancer<sup>13,14</sup> (Figs. 4–5). These factors help in determining the therapeutic approach.<sup>15</sup> Size is an important independent factor related to non-lifting sign. Ferrara F et al.<sup>16</sup> showed this relationship in lesions  $\geq 25$  mm. Furthermore, according to guidelines of the Japan Gastroenterological Endoscopy Society (JGES),<sup>12</sup> using magnifying endoscopy, known as optical biopsy, is more effective and

highly accurate both for distinction between adenoma and adenocarcinoma and for evaluation of invasion depth, than carrying out a simple biopsy, which, in addition to not providing a qualitative diagnosis, may cause fibrosis, thus hindering endoscopic treatment.

High definition colonoscopy and chromoendoscopy are also widely used in the Western world. Averbach M et al.<sup>17</sup> had 79.7% accuracy, 88.8% sensitivity, 55% specificity, a VPP of 84.2% and a VPN of 64.7% in the differential diagnosis of neoplastic and non-neoplastic lesions. Yoshida et al.<sup>18</sup> studied the surface pattern of 151 polyps using the FICE system without magnification and reported an accuracy of 89.4%.

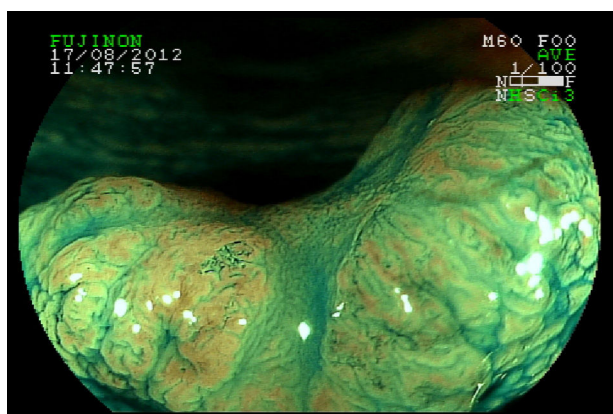

**Figure 4** Pit pattern type Vn (Kudo's Classification). Adenocarcinoma with massive invasion of the submucosa.

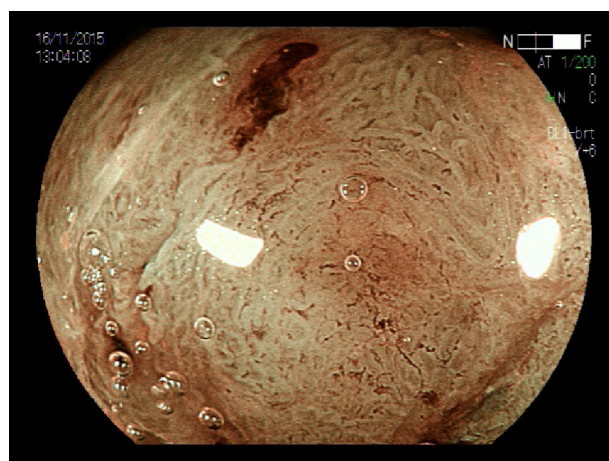

**Figure 5** Capillary pattern type C3 (Hiroshima's Classification). Adenocarcinoma with massive invasion of the submucosa.

A recent study showed similar accuracy for measuring invasion depth of early CCR when comparing magnifying chromoendoscopy and EUS, in terms of submucosal invasion depth  $< 1000 \mu\text{m}$  (both with accuracy = 71.2%) and deeper invasion (accuracy of 68.6% vs 70.9%, respectively).<sup>22</sup> Other 2 prospective studies comparing these techniques demonstrated significant better figures for EUS.<sup>23,24</sup>

Endoscopic ultrasound (EUS) and Magnetic resonance imaging (MRI) are comparable in terms of accuracy and safety in the evaluation of wall penetration and perirectal nodal involvement and, consequently influence the management strategy.<sup>25,26</sup> Both techniques present similar results for T and N staging of rectal cancer. EUS performs better than MRI in T1 cancers, whereas MRI has better results with T4 lesions. So, to study rectal early cancer EUS technique can help more to indicate an endoscopic treatment or a minimally invasive surgical procedure.<sup>25</sup> Mukae et al.<sup>26</sup> estimated the invasion depth of 714 cases of early CRC on EUS and showed an overall diagnostic accuracy of 89%. Their results were significantly higher for rectal tumors, for protruding tumors and LSTs, and Tis cancer.

### 2.1. Risk evaluation

Studies have shown a strong correlation between lesion size and its potential for malignancy,<sup>19–21</sup> and larger lesions are considered to be at higher risk for submucosal invasion and lymph node involvement.<sup>27</sup> A greater malignant potential for lesions  $> 10 \text{ mm}$  ( $p < 0.0001$ ) was observed by Reinhart et al.,<sup>28</sup> regardless of morphology. However, there have been series showing that small, non-polypoid lesions are more likely to contain carcinoma and a deeper infiltration of the submucosa, when compared to larger polypoid lesions.<sup>29–31</sup> Kurisu et al.<sup>29</sup> have investigated the development and progression of early CRC, and observed that non-polypoid lesions were significantly smaller than polypoid ones and presented with deeper invasion of the submucosa. Soetikno et al.<sup>31</sup> have also found that non-polypoid lesions were more likely to contain carcinoma (OR = 9.78) than polypoid ones, regardless of their size. Santos et al.<sup>32</sup> showed that the presence of advanced histology was significantly more frequent in non-polypoid neoplasms than in polypoid lesions ( $p = 0.007$ ). The probability of non-polypoid lesions having advanced histology was twice higher ( $p = 0.007$ ), and when non-polypoid lesions were classified as flat or depressed type, presence of high-grade dysplasia or cancer was detected in 2% and 41.3% of the lesions, respectively, while being detected in 1.9% of polypoid lesions. However, when considering this risk for depressed lesions, advanced histology was 36-fold more likely to occur in this type of non-polypoid lesion. Matsuda et al.<sup>30</sup> have shown a similar aggressiveness and malignant potential when comparing smaller and larger lesions.

Santos et al.<sup>32</sup> found four (5.3%) adenocarcinomas among the 76 neoplasms  $\geq 20 \text{ mm}$ , and 29 (38.2%) adenomas with high-grade dysplasia. Therefore, 43.4% presented with advanced histology. All adenocarcinomas were located in the left colon, but only one lesion had massively invaded the submucosa (1.3%). In the study by Ahlawat et al.,<sup>33</sup> 183 lesions of the colon and rectum  $\geq 20 \text{ mm}$ , most of them sessile, were removed endoscopically, and the rate of invasive carcinoma was 10%.

Luigiano et al.<sup>34</sup> have shown increased malignancy in sessile polypoid lesions when compared to non-polypoid, superficial lesions (21.6% vs 6%,  $p = 0.0013$ ). Another series has examined the risk of lymph node metastases in patients with invasive pedunculated polypoid type CRC. Among the patients that were treated surgically, the incidence of lymph node metastases was 3.5% (8/230); however, the incidence was 0% (0/101) in patients with invasion of the polyp head and 6.2% (8/129) when the invasion occurred at the polyp stalk.<sup>35</sup> Caputi et al.<sup>19</sup> have reported malignancy in 9.3% of lesions  $\geq 20 \text{ mm}$ , with 3.3% of invasive carcinomas.

There was no statistical difference when comparing the site of the neoplasms with the occurrence of advanced histology, but all 15 polypoid tumors with advanced histology were located in the left colon, whereas 72.2% (13/18) of non-polypoid neoplasms were in the right colon.<sup>40</sup> This was corroborated by Rondagh et al.<sup>36</sup>, who found that proximal neoplasms with advanced histology were more likely to be non-polypoid (OR 4.68,  $p = 0.006$ ).

Chung et al.<sup>37</sup> have shown a 6-fold higher incidence of metachronous advanced neoplasms for patients in the high-risk group, when compared to individuals without adenomas at the index colonoscopy, considering that the size  $\geq 10 \text{ mm}$  is an independent predictor.

Martinez et al.<sup>38</sup> have observed a 15.5% risk of advanced neoplasm during follow-up in the high-risk group and of 6.9% in the low risk group. The risk of invasive cancer was 1.2% in patients who had adenomas  $\geq 20 \text{ mm}$  at the index colonoscopy and 1.3% in patients who presented lesions with high-grade dysplasia. Compared to patients with adenomas smaller than 20 mm at the baseline colonoscopy, the adjusted probability for advanced neoplasm was 2.99.

### 3. Management

The discontinuation or not of anti-thromboembolic therapy before endoscopic resection should be performed as recommended by published guidelines. The European Society of Gastrointestinal Endoscopy (ESGE) guideline<sup>39</sup> recommends that the management of antiplatelet agents (APA) should be based on the thrombotic risk of the patient and the risk of bleeding of the procedure. To patients with low thrombotic risk (Coronary DES  $> 12$  months previously, bare metal coronary stents inserted  $> 6$  weeks previously without associated risk factors, stroke without cardiac failure  $> 6$  weeks previously) in endoscopy with high bleeding risk (EUS-FNA of cysts, EMR and ESD) the recommendations are to stop aspirin 5 days prior to the procedure; in patients taking thienopyridine alone, it is recommended to substitute it for aspirin. Patients with high thrombotic risk (Coronary DES performed  $\leq 12$  months previously, bare metal coronary stents inserted  $\leq 6$  weeks previously or  $> 6$  weeks with associated risk factors, stroke  $\leq 6$  weeks previously) and with high bleeding risk, the procedure should be delayed and/or a cardiologist should be consulted to discuss temporary cessation of a thienopyridine. Aspirin should be maintained in all cases. The American Society for Gastrointestinal Endoscopy (ASGE) guideline<sup>40</sup> recommends that clopidogrel or ticlopidine should be removed for about 7–10 days before an elective procedure in patients with a recently placed vascular stent or acute coronary syndrome. The APA may be

reinitiated as soon as deemed safe with consideration of the patient's condition. Warfarin anticoagulation should be suspended in patients with a low risk of thromboembolic complications in the periendoscopic period, but the ASGE suggests continuing the anticoagulation in patients at higher risk of thromboembolic events, switching to unfractionated heparin and low molecular weight heparin before the endoscopic procedure.

## 4. Endoscopic treatment modalities

### 4.1. Polypectomy

It is the technique indicated for pedunculated or subpedunculated lesions. The most common method of removing colon polyps is endoscopic resection, such as snare resection, among others, with or without fluid injection into the submucosal layer. Pedunculated polyps have the feeding artery running through the pedicle. Safety and effectiveness of endoscopic polypectomy of large colorectal polyps should be the main goals of this procedure, where diathermal snare is the most used accessory. The most common complication after polypectomy is, by far, hemorrhage, and bleeding is oftener after polypectomy for large polyps with a thick pedicle.

### 4.2. Endoscopy mucosal resection (EMR)

EMR is a minimally invasive, easy-to-learn, safe and effective technique used in the treatment of premalignant lesions and early carcinomas that have a low risk of lymph node metastasis. The most common technique is the 'inject and cut' EMR, originally described in 1973 by Deyhle et al.<sup>41</sup> This technique involves the injection of saline solution into the submucosal layer under the lesion to be removed in order to lift the lesion and create a fluid cushion between the mucosa and the muscular wall, mitigating thermal effects on the organ wall, thus reducing the risk of perforation and bleeding and facilitating *en bloc* resection of lesions. Hyaluronic acid, glycerol, and hydroxypropylmethylcellulose (HPMC) are other injection options and appear to have a more durable cushioning effect. Unfortunately, these agents are expensive and are not readily available in most Endoscopy units, and are difficult to inject. A comparative study between a hypertonic solution and saline solution showed a lower volume of fluid injected into the submucosa in the former solution ( $p=0.033$ ), fewer injections were needed to maintain the submucosal elevation, especially in lesions  $>40$  mm ( $p=0.039$ ), and submucosal elevation time was longer ( $p=0.043$ ).<sup>42</sup>

EMR is a less invasive alternative to surgical removal of adenomas, including large-size tumors,<sup>43–47</sup> intramucosal carcinoma, and minimally invasive submucosal carcinoma.<sup>47–49</sup> Furthermore, Tanaka et al.<sup>50</sup> reported that well- or moderately differentiated carcinomas within 1500  $\mu$ m invasion are curatively treated by EMR, provided that no vascular involvement is observed. EMR has represented a major advance in therapy by allowing the resection of superficial lesions and also allowing the removal of large sessile lesions and laterally spreading tumors (LST). These larger lesions may be removed in pieces (piecemeal

resection). This method has made endoscopic treatment safer, minimizing the risk of complications. To confirm recurrence (or residual neoplasm) follow-up colonoscopy should be done between 2 and 6 months after resection by the piecemeal technique.<sup>11,12</sup>

*En bloc* resection is the optimal treatment of colorectal neoplasms, especially adenocarcinomas, facilitating histopathological diagnosis and allowing lymphovascular invasion and invasion depth to be properly evaluated. Lesions up to 20 mm in size can be easily removed *en bloc* by EMR. The choice between piecemeal EMR and endoscopic submucosal dissection (ESD) for large LSTs should be based on LST subtype and, when indicated, on magnification chromoendoscopy, as well as local expertise.<sup>12</sup>

Most LSTs are of the granular type and are more frequent in the right colon.<sup>51</sup> Previous studies<sup>51,52</sup> have identified large lesions, with pseudo depression and large nodules ( $\geq 10$  mm), as predictors of higher aggressiveness of LSTs, but most LSTs are adenomatous lesions, even when they reach large diameters, allowing endoscopic resection to be performed. Prior to selection of the resection technique, it is important to distinguish between adenoma and adenocarcinoma. Virtual chromoendoscopy or real-time chromoendoscopy (using indigo carmine) allow defining their pit and capillary patterns, influencing the choice of approach to LST management.

### 4.3. Endoscopic submucosal dissection (ESD)

In ESD technique, the solution is injected into the submucosa of a tumor through the injection needle. The circumference of the lesion is incised using a knife for ESD with electrical cutting current, and the submucosal layer is dissected. This technique can resect the lesion in one piece regardless of its size and shape. When it starts dissecting the submucosa and after circumferential incision of the lesion, the resection is finished using a snare, it is called hybrid ESD.

The traditional and most commonly used fluid for submucosal injection for endoscopic resection of large colorectal polyps is saline solution; however, it is difficult to maintain adequate mucosal elevation, due to its rapid absorption. A prolonged submucosal elevation provides an advantage for the resection of large and giant sessile lesions, because it is less often necessary to interrupt the procedure by injecting more submucosal fluid and maintain the elevation. This is achieved by hypertonic solutions, such as hypertonic saline solution and dextrose water  $>15\%$ .<sup>53</sup>

ESD is indicated for lesions  $>20$  mm, lesions that are difficult to be removed *en bloc* by EMR, lesions with type Vi pit pattern (irregular arrangement – Kudo's Classification), carcinomas with shallow submucosal invasion, mucosal tumors with fibrosis, and recurrent or residual early carcinomas after endoscopic resection.<sup>9,12</sup> A Japanese multicentre study<sup>54</sup> demonstrated a significantly higher *en bloc* resection rate with ESD than with conventional endoscopic resection (94.5% vs 56.9%,  $p<0.01$ ). Saito Y et al.<sup>55</sup> had *en bloc* resection and curative rates (R0) of 90% and 87%, respectively. Toyonaga et al.<sup>56</sup> observed that procedure time was faster in hybrid ESD ( $p<0.0001$ ), but the *en bloc* resection rate was significantly higher in ESD than in hybrid

ESD ( $p = 0.0044$ ). The complication rate in hybrid ESD tended to be higher, but without reaching statistical significance.

LST-G-N with large nodule and LST-NG-PD, which may have multifocal submucosal invasion, whose foci are often difficult to detect, should be removed preferably by en bloc resection, for which ESD is indicated, with reduced recurrence rates.<sup>9</sup>

The ESGE states that the majority of colonic and rectal superficial lesions can be effectively removed in a curative way by standard polypectomy and/or by EMR (strong recommendation, moderate quality evidence). ESD can be considered for removal of colonic and rectal lesions with high suspicion of limited submucosal invasion that is based on two main criteria of depressed morphology and irregular or nongranular surface pattern, particularly if the lesions are larger than 20 mm; or ESD can be considered for colorectal lesions that otherwise cannot be optimally and radically removed by snare-based techniques (strong recommendation, moderate quality evidence).<sup>57</sup>

The ESD technique, however, is more complex than EMR and has been associated with a long learning curve; long procedure time and significantly more complications, especially perforation,<sup>58</sup> and its use should be limited to specialized centers. So, when ESD expertise is not available, EMR piecemeal technique is a good option for the treatment of LSTs. Endoscopic resection should be tried and the final decision taken after pathologic evaluation.

## 5. Surgical techniques

In two metanalytic reviews, the disease-free and overall survival rates for stages I, II, and III colon cancer did not differ when comparing laparoscopic-assisted vs open colectomy. So, laparoscopically assisted colectomy for cancer is oncologically safe.<sup>59,60</sup>

Transanal endoscopic microsurgery (TEM) is a minimally invasive technique for excision of rectal tumors that avoids conventional pelvic resectional surgery along with its risks and side effects. Sajid MS et al.<sup>61</sup> observed a higher risk of local recurrence ( $p < 0.003$ ) and overall recurrence ( $p < 0.01$ ) following this technique compared with radical surgery (RR). The risk of distant recurrence, overall survival and mortality were similar. TEM was associated with a shorter operation time and hospital stay and a reduced risk of postoperative complications ( $p < 0.0001$ ).

A systematic review has not shown difference between TEM and transanal excision in the postoperative complication rate. TEM had a higher rate of negative microscopic margins ( $p < 0.001$ ), had a reduced rate of specimen fragmentation ( $p < 0.001$ ) and lesion recurrence ( $p < 0.001$ ) compared with transanal excision.<sup>62</sup>

Transanal minimally invasive surgery (TAMIS) has emerged as an alternative to TEM for resection of benign polyps and early cancers of the rectum. This technique uses ordinary laparoscopic instruments to achieve high-quality local excision. In a recent study no difference was observed between the two techniques regarding the accuracy of dissection, but dissection and suturing were significantly quicker in the TEM group.<sup>63</sup>

Kawaguti et al.<sup>64</sup> showed *en bloc* resection rates with free margins in 81.8% of patients in the ESD group and 84.6% of patients in the TEM group ( $p = 0.40$ ). No difference was

observed regarding mean tumor size ( $p = 0.13$ ), local recurrence, mean procedure time ( $p = 0.69$ ) and mean hospital stay ( $p = 0.81$ ).

### 5.1. Recurrence

Recurrence (or residual neoplasm) was defined as the presence of neoplastic tissue in the area of previous resection, as diagnosed by follow-up colonoscopy. Lesions that have an increased risk of incomplete resection or recurrence are lesions  $> 40$  mm, those involving the ileocecal valve, the appendix, a diverticulum or the dentate line.<sup>11</sup> The non-lifting sign after submucosal injection, prior failed attempt of resection or recurrence at the site of previous resection are also associated with disease recurrence.

Recurrence ranges in the literature from 1.2 to 55% according to a variety of risk factors.<sup>34,46,65–67</sup> Most series have reported a higher recurrence rate associated with piecemeal resection as compared with en bloc resection.<sup>16,34,68</sup> On the other hand, Lim et al.<sup>69</sup> found no difference between the two techniques.

In our experience,<sup>15</sup> it was observed a greater recurrence rate with piecemeal EMR ( $p < 0.01$ ), advanced neoplasms ( $p = 0.01$ ), and carcinomas ( $p = 0.04$ ). Piecemeal resection of malignancy was identified as an independent risk factor for incomplete resection (OR 3.36,  $p = 0.013$ ). Recurrence has also been associated with resection of more pieces of LST.<sup>70</sup> A retrospective Japanese study<sup>71</sup> demonstrated a significantly lower recurrence after ESD than after piecemeal EMR (2% vs 14%,  $p < 0.0001$ ), and a multicenter study<sup>54</sup> reported a 98% 5yr. free-recurrence rate after ESD. Another study demonstrated a significant increase in the number of endoscopic procedures in lesions  $> 40$  mm ( $p < 0.001$ ) and a greater need for surgical treatment ( $p < 0.001$ ).<sup>72</sup> A prospective multicenter study in Japan<sup>73</sup> showed that significant factors associated with recurrence after endoscopic resection for large colorectal neoplasia were piecemeal EMR, granular subtype LSTs, lesions  $\geq 40$  mm, no pre-treatment magnification, and  $\leq 10$  years of experience in conventional endoscopic resection. This way, the thorough surveillance and the complete removal of colorectal neoplasms are of paramount importance. Robertson et al.<sup>74</sup> have observed 11(19%) cases of CRC in colonoscopic surveillance, possibly associated with incomplete resection of the lesions.

### 5.2. Adverse events and management

Immediate bleeding can occur in up to 10% of the cases of polypectomy, and can also present as early or late bleeding.<sup>75,76</sup> This complication could be treated endoscopically by injection therapy, endoloop, argon plasma coagulation and hemoclips. Adrenaline injection reduces post-polypectomy early bleeding, but not late bleeding. Endoloop or hemoclip could be used as single therapy or in combination (Fig. 6A–C). Late bleeding can occur even 15 days after polypectomy due to the ulcer caused by the thermal effect of the procedure.<sup>77</sup> Buddingh et al.<sup>78</sup> found that right colon lesions bled oftener after polypectomy, than left-sided ones (OR = 4.67,  $p = 0.001$ ), and there was an increase in the bleeding risk of 13% for each mm increase in the polyp diameter (OR 1.13,  $p < 0.001$ ).

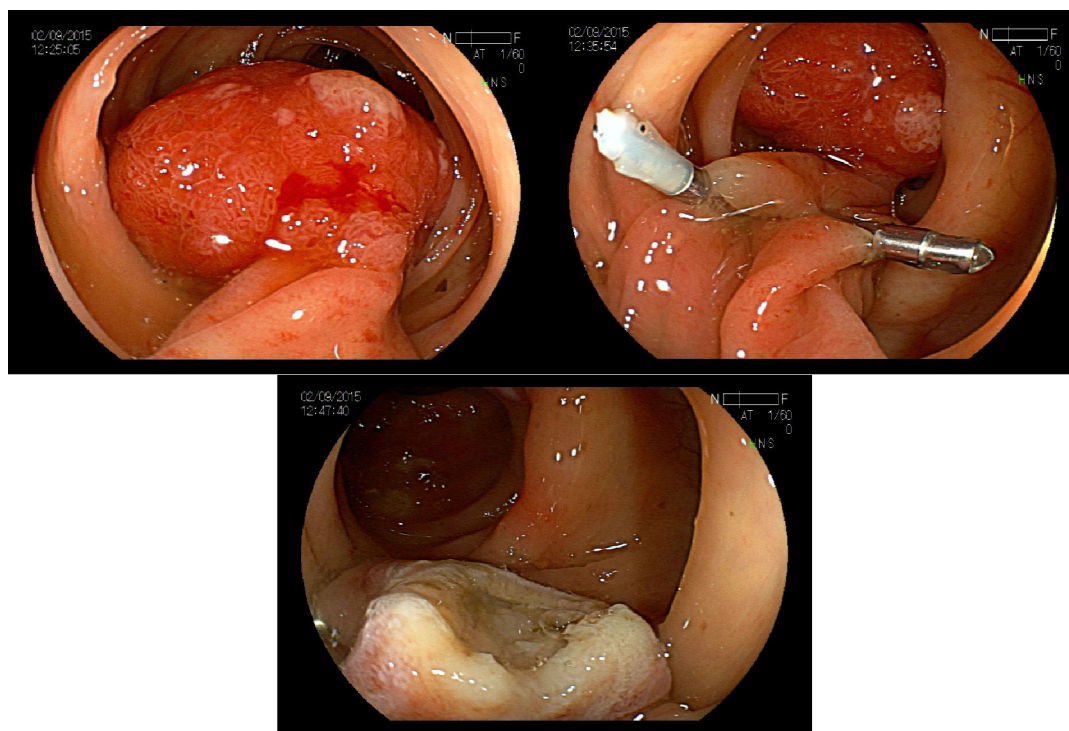

**Figure 6** (A) Polypoid lesion type 0-Ip; (B) Prophylaxis of bleeding by clipping the stalk; (C) Post-polypectomy appearance.

In a randomized study evaluating two arms of 50 resected polyps each, there was less cases of post polypectomy hemorrhage in the group, which received adrenalin injection at the base or pedicle of the polyp (2% vs 16%).<sup>79</sup>

A metaanalysis pointed out that early post polypectomy bleeding is significantly diminished, when a prophylactic therapy is adopted.<sup>80</sup> This study also showed that combined therapy is more effective than monotherapy in the prophylaxis of post polypectomy bleeding. However there was no significant reduction in late bleeding irrespective of the chosen method, either alone or in combination.

Bleeding is considered the most common complication after ESD, occurring in 0.4–16% of the cases.<sup>45,81–83</sup> Ferrara et al.<sup>16</sup> concluded that bleeding was significantly related to malignancy. The use of preventive hemoclips after endoscopic resection is controversial. A randomized trial<sup>84</sup> showed that preventive clipping did not decrease the delayed bleeding (0.98% vs 0.96%), while the Japan Gastroenterological Endoscopy Society suggests that clipping may be effective for patients with large lesions or for those undergoing antithrombotic therapy.<sup>12</sup>

Perforation has been reported to occur in 0–4% of cases.<sup>80,85–87</sup> Caputi et al.<sup>19</sup> reported in their series a 2.3% perforation rate after EMR (all polypoid carcinomas). Swan et al.<sup>88</sup> described a target sign as a marker of muscularis propria resection and, therefore, potential perforation during EMR of colorectal lesions, with an incidence of 3.8% for *en bloc* resection and 1.6% for piecemeal resection ( $p=0.16$ ). An increased risk of perforation occurs in right-sided lesions, because the wall of the right colon is thinner. Delayed perforation is rare. Most cases occur in the first 14 h after resection and are oftener related to ESD.

A Japanese prospective multicenter study demonstrated that age under 60 years was a risk factor for bleeding, and *en bloc* resection and Vienna classification types 4–5 were risk factors for perforation.<sup>89</sup>

Low perforation rates have been reported for diagnostic and therapeutic colonoscopy, but serious complications with high rates of morbidity and mortality can occur. Perforations in diagnostic colonoscopy are larger than those in therapeutic colonoscopy, with surgery traditionally been indicated for the former and usually a conservative approach for the latter.<sup>90,91</sup> Kim JS et al.<sup>92</sup> had successful endoscopic closure in 81.3% of diagnostic colonoscopy-associated perforation patients. This suggests that immediate endoscopic closure with clips can be attempted for diagnostic perforations as well as therapeutic colonoscopy-associated perforations. The sigmoid colon is known as the most frequent perforation site. Perforation rates for ESD were significantly higher than those for polypectomy or EMR ( $p<0.01$ ).<sup>93</sup> Lesions > 40 mm (OR 3.90,  $p<0.001$ ) and location at the ileocecal valve (OR 2.13,  $p<0.01$ ) are recognized as strong risk factors for adverse events in endoscopic procedures.<sup>94</sup> Polypectomies performed by unexperienced endoscopists were shown to have almost a three-fold increase in the risk of complications (OR 2.96,  $p=0.0008$ ).<sup>95</sup>

### 5.3. Early colorectal cancer

According to the 2014 guidelines of the Japanese Society for Cancer of the Colon and Rectum,<sup>96</sup> carcinomas treated by endoscopic resection are considered cured if they are T1 with a tumor-negative vertical margin, well or moderately differentiated, with a submucosal invasion depth <1000  $\mu\text{m}$ ,

absence of vascular invasion with tumor budding grade 1. T1 carcinomas should have additional surgical treatment if they present a tumor-positive vertical margin, vascular invasion, are poorly differentiated, have submucosal invasion depth >1000  $\mu$ m and the tumor budding is graded as 2 or 3.

## 6. Conclusions

Large colorectal lesions ( $\geq 20$  mm) tend to present with advanced histology, are more difficult to resect and are associated with more complications after endoscopic therapy. Although these caveats, endoscopic treatment is an effective therapy for large colorectal neoplasms, even the malignant ones, and may be done *en bloc* or by piecemeal resection, depending on the morphology of the lesion or local expertise, although lesions should preferably be resected *en bloc*. Proper lesion evaluation with magnification and chromoendoscopy (either virtual or real), EUS or MRI should be performed prior to removal depending on lesion site, morphology or availability of these methods. Surgical resection should be reserved for those cases with massive submucosal invasion or other unfavorable pathological features.

## Ethical disclosures

**Protection of human and animal subjects.** The authors declare that no experiments were performed on humans or animals for this study.

**Confidentiality of data.** The authors declare that no patient data appear in this article.

**Right to privacy and informed consent.** The authors declare that no patient data appear in this article.

## Conflicts of interest

The authors have no conflicts of interest to declare.

## References

1. Morson BC. Evolution of cancer of the colon and rectum. *Cancer*. 1974;34:845–9.
2. Zauber AG, Winawer SJ, O'Brien MJ, Lansdorp-Vogelaar I, van Ballegooijen M, Hankey BF, et al. Colonoscopic polypectomy and long-term prevention of colorectal-cancer deaths. *N Engl J Med*. 2012;366:687–96.
3. Hassan C, Quintero E, Dumonceau JM, Regula J, Brandão C, Chaussade S, et al. Post-polypectomy colonoscopy surveillance: European Society of Gastrointestinal Endoscopy (ESGE) Guideline. *Endoscopy*. 2013;45:842–51.
4. Fenoglio-Preiser CM, Noffsinger AE, Stemmermann GN, Lanz PE, Listrom MB, Rilke FO. Neoplastic lesions of the small intestine. In: Fenoglio-Preise CM, editor. *Gastrointestinal pathology. An atlas and text*. Philadelphia, New York: Lippincott-Raven; 1999. p. 481–95.
5. Kobayashi N, Saito Y, Uraoka T, Matsuda T, Suzuki H, Fujii T, et al. Treatment strategy for laterally spreading tumors in Japan: before and after the introduction of endoscopic submucosal dissection. *J Gastroenterol Hepatol*. 2009;24:1387–92.
6. Tanaka S, Oka S, Chayama K. Colorectal endoscopic submucosal dissection: present status and future perspective, including its differentiation from endoscopic mucosal resection. *J Gastroenterol*. 2008;43:641–51.
7. Participants in the Paris Workshop: the Paris endoscopic classification of superficial neoplastic lesions esophagus, stomach, and colon. *Gastrointest Endosc*. 2003;58:S3–43.
8. Kudo S, Lambert R, Allen JI, Fujii H, Fujii T, Kashida H, et al. Nonpolypoid neoplastic lesions of the colorectal mucosa. *Gastrointest Endosc*. 2008;68:S3–47.
9. Tanaka S, Saitoh Y, Matsuda T, Igarashi M, Matsumoto T, Iwao Y, et al. Evidence-based clinical practice guidelines for management of colorectal polyps. *J Gastroenterol*. 2015;50:252–60.
10. Huang Y, Liu S, Gong W, Zhi F, Pan D, Jiang B. Clinicopathologic features and endoscopic mucosal resection of laterally spreading tumors: experience from China. *Int J Colorectal Dis*. 2009;24:1441–50.
11. Rutter MD, Chattree A, Barbour JA, Thomas-Gibson S, Bhandari P, Saunders BP, et al. British Society of Gastroenterology/Association of Coloproctologists of Great Britain and Ireland guidelines for the management of large non-pedunculated colorectal polyps. *Gut*. 2015;0:1–27.
12. Tanaka S, Kashida H, Saito Y, Yahagi N, Yamano H, Saito S, et al. JGES guidelines for colorectal endoscopic submucosal dissection/endoscopic mucosal resection. *Dig Endosc*. 2015;27:417–34.
13. Kudo S, Hirota S, Nakajima T, Hosobe S, Kusaka H, Kobayashi T, et al. Colorectal tumours and pit pattern. *J Clin Pathol*. 1994;47:880–5.
14. Kanao H, Tanaka S, Oka S, Hirata M, Yoshida S, Chayama K. Narrow-band imaging magnification predicts the histology and invasion depth of colorectal tumors. *Gastrointest Endosc*. 2009;69:631–9.
15. Santos CE, Malaman D, Pereira-Lima JC. Endoscopic mucosal resection in colorectal lesion: a safe and effective procedure even in lesions larger than 2 cm and in carcinomas. *Arq Gastroenterol*. 2011;48:242–7.
16. Ferrara F, Luigiano C, Gherzi S, Fabbri C, Bassi M, Landi P, et al. Efficacy, safety and outcomes of 'Inject and Cut' endoscopic mucosal resection for large sessile and flat colorectal polyps. *Digestion*. 2010;82:213–20.
17. Averbach M, Zanoni EC, Correa PA, Rossini G, Paccos JL, Alencar ML, et al. High resolution chromoendoscopy in the differential diagnosis of neoplastic and non-neoplastic polyps. *Arq Gastroenterol*. 2003;40:99–103.
18. Yoshida N, Naito Y, Inada Y, Kugai M, Inoue K, Uchiyama K, et al. The detection of surface patterns by flexible spectral imaging color enhancement without magnification for diagnosis of colorectal polyps. *Int J Colorectal Dis*. 2012;27:605–11.
19. Caputi IO, Ugenti I, Martinez G, Marino F, Francesco Altomare D, Memeo V. Endoscopic management of large colorectal polyps. *Int J Colorectal Dis*. 2009;24:749–53.
20. Consolo P, Luigiano C, Strangio G, Scaffidi MG, Giacobbe G, Di Giuseppe G, et al. Efficacy, risk factors and complications of endoscopic polypectomy: ten year experience at a single center. *World J Gastroenterol*. 2008;14:2364–9.
21. Uraoka T, Saito Y, Matsuda T, Ikehara H, Gotoda T, Saito D, et al. Endoscopic indications for endoscopic mucosal resection of laterally spreading tumours in the colorectum. *Gut*. 2006;55:1592–7.
22. Shimura T, Ebi M, Yamada T, Hirata Y, Nishiwaki H, Mizushima T, et al. Magnifying chromoendoscopy and endoscopic ultrasonography measure invasion depth of early stage colorectal cancer with equal accuracy on the basis of a prospective trial. *Clin Gastroenterol Hepatol*. 2014;12:662–8.
23. Matsumoto T, Hizawa K, Esaki M, Kurahara K, Mizuno M, Hirakawa K, et al. Comparison of EUS and magnifying

- colonoscopy for assessment of small colorectal cancers. *Gastrointest Endosc.* 2002;56:354–60.
24. Hurlstone DP, Brown S, Cross SS, Shorthouse AJ, Sanders DS. High magnification chromoscopic colonoscopy or high frequency 20 MHz mini probe endoscopic ultrasound staging for early colorectal neoplasia: a comparative prospective analysis. *Gut.* 2005;54:1585–9.
  25. Fernández-Esparrach G, Ayuso-Colella JR, Sendino O, Pagés M, Cuatrecasas M, Pellisé M, et al. EUS and magnetic resonance imaging in the staging of rectal cancer: a prospective and comparative study. *Gastrointest Endosc.* 2011;74:347–54.
  26. Mukae M, Kobayashi K, Sada M, Yokohama K, Koizumi W, Saegusa M. Diagnostic performance of EUS for evaluating the invasion depth of early colorectal cancers. *Gastrointest Endosc.* 2015;81:682–90.
  27. Ikard RW, Snyder RA, Roumie CL. Postoperative morbidity and mortality among veterans health administration patients undergoing surgical resection for large bowel polyps (Bowel Resection for Polyps). *Dig Surg.* 2013;30:394–400.
  28. Reinhardt K, Bannert C, Dunkler D, Salzl P, Trauner M, Renner F, et al. Prevalence of flat lesions in a large screening population and their role in colonoscopy quality improvement. *Endoscopy.* 2013;45:350–6.
  29. Kurisu Y, Shimoda T, Ochiai A, Nakanishi Y, Hirata I, Katsu KI. Histologic and immunohistochemical analysis of early submucosal invasive carcinoma of the colon and rectum. *Pathol Int.* 1999;49:608–16.
  30. Matsuda T, Saito Y, Fujii T, Uraoka T, Nakajima T, Kobayashi N, et al. Size does not determine the grade of malignancy of early invasive colorectal cancer. *World J Gastroenterol.* 2009;15:2708–13.
  31. Soetikno RM, Kaltenbach T, Rouse RV, Park W, Maheshwari A, Sato T, et al. Prevalence of nonpolypoid (flat and depressed) colorectal neoplasms in asymptomatic and symptomatic adults. *J Am Med Assoc.* 2008;299:1027–35.
  32. dos Santos CE, Malaman D, Mönkemüller K, Dos Santos Carvalho T, Lopes CV, Pereira-Lima JC. Prevalence of non-polypoid colorectal neoplasms in southern Brazil. *Dig Endosc.* 2015;27:361–7.
  33. Ahlawat SK, Gupta N, Benjamin SB, Al-Kawas FH. Large colorectal polyps: endoscopic management and rate of malignancy: does size matter. *J Clin Gastroenterol.* 2011;45:347–54.
  34. Luigiano C, Consolo P, Scaffidi MG, Strangio G, Giacobbe G, Alibrandi A, et al. Endoscopic mucosal resection for large and giant sessile and flat colorectal polyps: a single-center experience with long-term follow-up. *Endoscopy.* 2009;41:829–35.
  35. Matsuda T, Fukuzawa M, Uraoka T, Nishi M, Yamaguchi Y, Kobayashi N, et al. Risk of lymph node metastasis in patients with pedunculated type early invasive colorectal cancer: a retrospective multicenter study. *Cancer Sci.* 2011;102:1693–7.
  36. Rondagh EJ, Masclee AA, van der Valk ME, Winkens B, de Brüne AP, Kaltenbach T, et al. Nonpolypoid colorectal neoplasms: gender differences in prevalence and malignant potential. *Scand J Gastroenterol.* 2012;47:80–8.
  37. Chung SJ, Kim YS, Yang SY, Song JH, Kim D, Park MJ, et al. Five-year risk for advanced colorectal neoplasia after initial colonoscopy according to the baseline risk stratification: a prospective study in 2452 asymptomatic Koreans. *Gut.* 2011;60:1537–43.
  38. Martínez ME, Baron JA, Lieberman DA, Schatzkin A, Lanza E, Winawer SJ, et al. A pooled analysis of advanced colorectal neoplasia diagnoses after colonoscopic polypectomy. *Gastroenterology.* 2009;136:832–41.
  39. Boustiere C, Veitch A, Vanbiervliet G, Bulois P, Deprez P, Laquiere A, et al. Endoscopy and antiplatelet agents. European Society of Gastrointestinal Endoscopy (ESGE) Guideline. *Endoscopy.* 2011;43:445–58.
  40. ASGE Standards of Practice Committee, Anderson MA, Ben-Menachem T, Gan SI, Appalaneni V, Banerjee S, et al. Management of antithrombotic agents for endoscopic procedures. *GIE.* 2009;70:1060–70.
  41. Deyhle P, Largiader F, Jenny S, Fumagalli I. A method for endoscopic electro resection of sessile colonic polyps. *Endoscopy.* 1973;5:38–40.
  42. Katsinelos P, Kountouras J, Paroutoglou G, Chatzimavroudis G, Zavos C, Pilpilidis I, et al. A comparative study of 50% dextrose and normal saline solution on their ability to create submucosal fluid cushions for endoscopic resection of sessile rectosigmoid polyps. *Gastrointest Endosc.* 2008;68:692–8.
  43. Ahmad NA, Kochman ML, Long WB, Furth EE, Ginsberg GG. Efficacy, safety, and clinical outcomes of endoscopic mucosal resection: a study of 101 cases. *Gastrointest Endosc.* 2002;55:390–6.
  44. Giovannini M, Lopes CV. Endoscopic resection of superficial gastrointestinal tumors. *World J Gastroenterol.* 2008;14:4600–6.
  45. Mahadeva S, Rembacken BJ. Standard inject and cut endoscopic mucosal resection technique is practical and effective in the management of superficial colorectal neoplasms. *Surg Endosc.* 2009;23:417–22.
  46. Su MY, Hsu CM, Ho YP, Lien JM, Lin CJ, Chiu CT, et al. Endoscopic mucosal resection for colonic non-polypoid neoplasms. *Am J Gastroenterol.* 2005;100:2174–9.
  47. Fujiya M, Moriichi K, Saitoh Y, Watari J, Kohgo Y. Endoscopic piecemeal resection is a practical option to cure colorectal tumors. *Dig Endosc.* 2009;21:S28–30.
  48. Kudo S, Tamegai Y, Yamano H, Imai Y, Kogure E, Kashida H. Endoscopic mucosal resection of the colon: the Japanese technique. *Gastrointest Endosc Clin N Am.* 2001;11:519–35.
  49. Repici A, Pellicano R, Strangio G, Danese S, Fagoonee S, Malesci A. Endoscopic mucosal resection for early colorectal neoplasia: pathologic basis, procedures, and outcomes. *Dis Colon Rectum.* 2009;52:1502–15.
  50. Tanaka S, Haruma K, Nagata Oh-EH, Hirota Y S, Furudoi A, et al. Conditions of curability after endoscopic resection for colorectal carcinoma with submucosally massive invasion. *Oncol Rep.* 2000;7:783–8.
  51. Kim BC, Chang HJ, Han KS, Sohn DK, Hong CW, Park JW, et al. Clinicopathological differences of laterally spreading tumors of the colorectum according to gross appearance. *Endoscopy.* 2011;43:100–7.
  52. Kaku E, Oda Y, Murakami Y, Goto H, Tanaka T, Hasuda K, et al. Proportion of flat- and depressed-type and laterally spreading tumor among advanced colorectal neoplasia. *Clin Gastroenterol Hepatol.* 2011;9:503–8.
  53. Fujishiro M, Yahagi N, Kashimura K, Matsuura T, Nakamura M, Kakushima N, et al. Tissue damage of different submucosal injection solutions for EMR. *Gastrointest Endosc.* 2005;62:933–42.
  54. Nakajima T, Saito Y, Tanaka S, Iishi H, Kudo SE, Ikematsu H, et al. Current status of endoscopic resection strategy for large, early colorectal neoplasia in Japan. *Surg Endosc.* 2013;27:3262–70.
  55. Saito Y, Otake Y, Sakamoto T, Nakajima T, Yamada M, Haruyama S, et al. Indications for and technical aspects of colorectal endoscopic submucosal dissection. *Gut Liver.* 2013;7:263–9.
  56. Toyonaga T, Man-I M, Morita Y, Azuma T. Endoscopic submucosal dissection (ESD) versus simplified/hybrid ESD. *Gastrointest Endosc Clin N Am.* 2014;24:191–9.
  57. Pimentel-Nunes P, Dinis-Ribeiro M, Ponchon T, Repici A, Vieth M, De Ceglie A, et al. Endoscopic submucosal dissection: European Society of Gastrointestinal Endoscopy (ESGE) Guideline. *Endoscopy.* 2015;47:829–54.
  58. Xu MD, Wang XY, Li QL, Zhou PH, Zhang YQ, Zhong YS, et al. Colorectal lateral spreading tumor subtypes: clinicopathology and outcome of endoscopic submucosal dissection. *Int J Colorectal Dis.* 2013;28:63–72.

59. Theophilus M, Platell C, Spilsbury K. Long-term survival following laparoscopic and open colectomy for colon cancer: a meta-analysis of randomized controlled trials. *Colorectal Dis.* 2014;16:75–81.
60. Bonjer HJ, Hop WC, Nelson H, Sargent DJ, Lacy AM, Castells A, et al. Laparoscopically assisted vs open colectomy for colon cancer: a meta-analysis. *Arch Surg.* 2007;142:298–303.
61. Sajid MS, Farag S, Leung P, Sains P, Miles WF, Baig MK. Systematic review and meta-analysis of published trials comparing the effectiveness of transanal endoscopic microsurgery and radical resection in the management of early rectal cancer. *Colorectal Dis.* 2014;16:2–14.
62. Clancy C, Burke JP, Albert MR, O'Connell PR, Winter DC. TEM versus standard transanal excision for the removal of rectal neoplasms: a systematic review and meta-analysis. *Dis Colon Rectum.* 2015;58:254–61.
63. Rimonda R, Arezzo A, Arolfo S, Salvai A, Morino M. TransAnal Minimally Invasive Surgery (TAMIS) with SILS™ port versus Transanal Endoscopic Microsurgery (TEM): a comparative experimental study. *Surg Endosc.* 2013;27:3762–8.
64. Kawaguti FS, Nahas CS, Marques CF, Martins BC, Retes FA, Medeiros RS, et al. Endoscopic submucosal dissection versus transanal endoscopic microsurgery for the treatment of early rectal cancer. *Surg Endosc.* 2014;28:1173–9.
65. Fukami N, Lee JH. Endoscopic treatment of large sessile and flat colorectal lesions. *Curr Opin Gastroenterol.* 2006;22:54–9.
66. Hurlstone DP, Fu KI, Brown SR, Thomson M, Atkinson R, Tiffin N, et al. EMR using dextrose solution versus sodium hyaluronate for colorectal Paris type I and 0-II lesions: a randomized endoscopist-blinded study. *Endoscopy.* 2008;40:110–4.
67. Zlatanic J, Wayne JD, Kim PS, Baiocco PJ, Gleim GW. Large sessile colonic adenomas: use of argon plasma coagulator to supplement piecemeal snare polypectomy. *Gastrointest Endosc.* 1999;49:731–5.
68. Mannath J, Subramanian V, Singh R, Telakis E, Ragunath K. Polyp recurrence after endoscopic mucosal resection of sessile and flat colonic adenomas. *Dig Dis Sci.* 2011;56:2389–95.
69. Lim TR, Mahesh V, Singh S, Tan BH, Elsadig M, Radhakrishnan N, et al. Endoscopic mucosal resection of colorectal polyps in typical UK hospitals. *World J Gastroenterol.* 2010;16:5324–8.
70. Terasaki M, Tanaka S, Oka S, Nakadoi K, Takata S, Kanao H, et al. Clinical outcomes of endoscopic submucosal dissection and endoscopic mucosal resection for laterally spreading tumors larger than 20 mm. *J Gastroenterol Hepatol.* 2012;27:734–40.
71. Saito Y, Fukuzawa M, Matsuda T, Fukunaga S, Sakamoto T, Uraoka T, et al. Clinical outcome of endoscopic submucosal dissection versus endoscopic mucosal resection of large colorectal tumors as determined by curative resection. *Surg Endosc.* 2010;24:343–52.
72. Lee TJW, Rees C, Nickerson C, Stebbing J, Abercrombie JF, McNally RJ, et al. Management of large sessile or flat colonic polyps in the English bowel cancer screening programme. *Br J Surg.* 2013;100:1633–9.
73. Oka S, Tanaka S, Saito Y, Iishi H, Kudo SE, Ikematsu H, et al. Local recurrence after endoscopic resection for large colorectal neoplasia: a multicenter prospective study in Japan. *Am J Gastroenterol.* 2015;110:697–707.
74. Robertson DJ, Lieberman DA, Winawer SJ, Ahnen DJ, Baron JA, Schatzkin A, et al. Colorectal cancers soon after colonoscopy: a pooled multicohort analysis. *Gut.* 2014;63:949–56.
75. Dobrowolski S, Dobosz M, Babicki A, Glowacki J, Nalecz A. Blood supply of colorectal polyps correlates with risk of bleeding after colonoscopic polypectomy. *Gastrointest Endosc.* 2006;63:1004–9.
76. Kim HS, Kim TI, Kim WH, Kim YH, Kim HJ, Yang SK, et al. Risk factors for immediate postpolypectomy bleeding of the colon: a multicenter study. *Am J Gastroenterol.* 2006;101:1333–41.
77. Whitlow CB. Endoscopic treatment for lower gastrointestinal bleeding. *Clin Colon Rectal Surg.* 2010;23:31–6.
78. Buddingh KT, Herngreen T, Haringsma J, van der Zwet WC, Vleggaar FP, Breumelhof R, et al. Location in the right hemi-colon is an independent risk factor for delayed post-polypectomy hemorrhage: a multi-center case-control study. *Am J Gastroenterol.* 2011;106:1119–24.
79. Dobrowolski S, Dobosz M, Babicki A, Dymecki D, Hac S. Prophylactic submucosal saline-adrenaline injection in colonoscopic polypectomy: prospective randomized study. *Surg Endosc.* 2004;18:990–3.
80. Li LY, Liu QS, Li L, Cao YJ, Yuan Q, Liang SW, et al. A meta-analysis and systematic review of prophylactic endoscopic treatments for postpolypectomy bleeding. *Int J Colorectal Dis.* 2011;26:709–19.
81. Doniec JM, Lohnert MS, Schniewind B, Bokelmann F, Kremer B, Grimm H. Endoscopic removal of large colorectal polyps: prevention of unnecessary surgery. *Dis Colon Rectum.* 2003;46:340–8.
82. Hirasaki S, Kozu T, Yamamoto H, Sano Y, Yahagi N, Oyama T, et al. Usefulness and safety of 0.4% sodium hyaluronate solution as a submucosal fluid cushion for endoscopic resection of colorectal mucosal neoplasms: a prospective multi-center open-label trial. *BMC Gastroenterol.* 2009;9:1–9.
83. Tanaka S, Haruma K, Oka S, Takahashi R, Kunihiro M, Kitadai Y, et al. Clinicopathologic features and endoscopic treatment of superficially spreading colorectal neoplasms larger than 20 mm. *Gastrointest Endosc.* 2001;54:62–6.
84. Shioji K, Suzuki Y, Kobayashi M, Nakamura A, Azumaya M, Baba Y, et al. Prophylactic clip application does not decrease delayed bleeding after colonoscopic polypectomy. *Gastrointest Endosc.* 2003;57:691–4.
85. Bergmann U, Beger HG. Endoscopic mucosal resection for advanced non-polypoid colorectal adenoma and early stage carcinoma. *Surg Endosc.* 2003;17:475–9.
86. Jameel JK, Pillinger SH, Moncur P, Tsai HH, Duthie GS. Endoscopic mucosal resection (EMR) in the management of large colorectal polyps. *Colorectal Dis.* 2006;8:497–500.
87. Hurlstone DP, Cross SS, Drew K, Adam I, Shorthouse AJ, Brown S, et al. An evaluation of colorectal endoscopic mucosal resection using high-magnification chromoscopic colonoscopy: a prospective study of 1000 colonoscopies. *Endoscopy.* 2004;36:491–8.
88. Swan MP, Bourke MJ, Moss A, Williams SJ, Hopper A, Metz A. The target sign: an endoscopic marker for the resection of the muscularis propria and potential perforation during colonic endoscopic mucosal resection. *Gastrointest Endosc.* 2011;73:79–85.
89. Wada Y, Kudo SE, Tanaka S, Saito Y, Iishii H, Ikematsu M, et al. Predictive factors for complications in endoscopic resection of large colorectal lesions: a multicenter prospective study. *Surg Endosc.* 2015;29:1216–22.
90. Luning TH, Keemers-Gels ME, Barendregt WB, Tan AC, Rosman C. Colonoscopic perforations: a review of 30,366 patients. *Surg Endosc.* 2007;21:994–7.
91. Avgerinos DV, Llaguna OH, Lo AY, Leitman IM. Evolving management of colonoscopic perforations. *J Gastrointest Surg.* 2008;12:1783–9.
92. Kim JS, Kim BW, Kim JI, Kim JH, Kim SW, Ji JS, et al. Endoscopic clip closure versus surgery for the treatment of iatrogenic colon perforations developed during diagnostic colonoscopy: a review of 115,285 patients. *Surg Endosc.* 2013;27:501–4.
93. Sagawa T, Kakizaki S, Iizuka H, Onozato Y, Sohara N, Okamura S, et al. Analysis of colonoscopic perforations at a local clinic and a tertiary hospital. *World J Gastroenterol.* 2012;18:4898–904.

94. Rutter MD, Nickerson C, Rees CJ, Patnick J, Blanks RG. Risk factors for adverse events related to polypectomy in the English Bowel Cancer Screening Programme. *Endoscopy*. 2014;46: 90–7.
95. Rabeneck L, Paszat LF, Hilsden RJ, Saskin R, Leddin D, Grunfeld E, et al. Bleeding and perforation after outpatient colonoscopy and their risk factors in usual clinical practice. *Gastroenterology*. 2008;135:1899–906.
96. Watanabe T, Itabashi M, Shimada Y, Tanaka S, Ito Y, Ajioka Y, et al. Japanese Society for Cancer of the Colon and Rectum (JSCCR) Guidelines 2014 for treatment of colorectal Cancer. *Int J Clin Oncol*. 2015;20:207–39.