CASOS CLÍNICOS CASE REPORTS

Trombocitopenia Imune: Uma Manifestação Hematológica Rara de Sarcoidose

Immune Thrombocytopenia: A Rare Haematological Manifestation of Sarcoidosis

Manuel Monteiro¹ (https://orcid.org/0000-0002-3435-6641), João Pimentel² (https://orcid.org/0000-0003-1908-8607), Mário Rodrigues¹ (https://orcid.org/0000-0002-2384-4471), Ana Costa¹ (https://orcid.org/0000-0002-7157-121X), Margarida Bentes de Jesus¹ (https://orcid.org/0000-0002-8224-3633)

Resumo:

A sarcoidose é uma doença granulomatosa multissistémica de etiologia desconhecida. Os pulmões representam o local de envolvimento primário; contudo, esta patologia pode afetar virtualmente qualquer órgão, resultando numa grande variedade de manifestações clínicas. As anormalidades hematológicas são incomuns, e mais frequentemente incluem a linfopenia e anemia. A trombocitopenia, por outro lado, é rara, e três mecanismos fisiopatológicos distintos foram descritos: destruição imune das plaquetas, esplenomegalia com hiperesplenismo, e infiltração da medula óssea. Apresentamos um caso de sarcoidose com envolvimento pulmonar e cutâneo, complicado com trombocitopenia aguda grave. O mielograma foi compatível com um processo imune, que foi assumido como a causa primária para a citopenia; adicionalmente, a biópsia óssea mostrou também múltiplos granulomas não caseosos, enquanto uma tomografia computorizada revelou esplenomegalia maciça. Não existem recomendações para a abordagem da trombocitopenia na sarcoidose. No nosso doente, o tratamento com imunoglobulina endovenosa e corticoides resultou na normalização da contagem de plaquetas.

Palavras-chave: Púrpura Trombocitopênica Idiopática/ etiologia; Sarcoidose/complicações; Trombocitopenia/etiologia.

Abstract:

Sarcoidosis is a multisystemic granulomatous disorder of unknown aetiology. Although the lungs are the primary site of involvement, the disease can affect virtually any organ, leading to a wide variety of clinical manifestations. Haematological abnormalities are uncommon, and most

¹Unidade Funcional Medicina 1.2, Hospital de São José, Centro Hospitalar Universitário de Lisboa Central, Lisboa, Portugal ²Interno de Formação Específica em Anatomia Patológica, Hospital de São José, Centro Hospitalar Universitário de Lisboa Central, Lisboa, Portugal

https://doi.org/10.24950/rspmi.545

frequently include lymphopenia and anaemia. Thrombocytopenia, however, is rare, and three distinct pathophysiological mechanisms have been described: immune platelet destruction, splenomegaly with hypersplenism, and bone marrow infiltration. We report a case of sarcoidosis presenting with pulmonary and cutaneous involvement, and severe acute thrombocytopenia. Bone marrow aspirate was consistent with an immune process, assumed as the primary cause for the cytopenia, but bone marrow biopsy also showed multiple noncaseating granulomas, and a CT scan revealed massive splenomegaly. There are no guidelines for the management of thrombocytopenia in sarcoidosis. In our patient, treatment with intravenous immune globulin and corticosteroids restored normal platelet count.

Keywords: Purpura, Thrombocytopenic, Idiopathic/etiology; Thrombocytopenia/etiology; Sarcoidosis/complications.

Introduction

Thrombocytopenia, first reported to occur in sarcoidosis in 1938,1 is a rare extrapulmonary manifestation, with an estimated incidence of 1%-2%.2 Three main pathophysiological mechanisms have been described, namely immune-mediated peripheral destruction, splenic sequestration, and bone marrow granulomatous involvement; the first mechanism appears to be more prevalent, and has been considered to account for more than 80% of cases of sarcoidosis-related thrombocytopenia.3 Current data on immune thrombocytopenia (ITP) in sarcoidosis are scarce, but suggest an often severe and acute onset, with favourable response to conventional treatment.3 We report a case of newly diagnosed sarcoidosis with pulmonary, cutaneous and bone marrow involvement, presenting with severe ITP, successfully treated with intravenous immune globulin and a prolonged course of corticosteroids.

Case Report

A 44-year-old man of Latin American ethnicity, former smoker with a medical history of dyspepsia and congenital

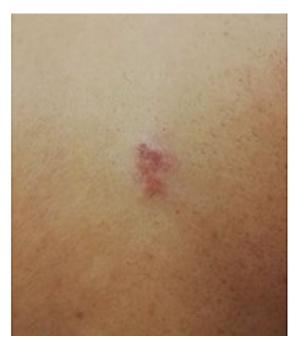

Figure 1: Erythematous papular lesion on patient's back.

ocular toxoplasmosis, presented to the emergency department with complaints of progressive asthenia, unintentional 11 kg weight loss, left upper quadrant abdominal pain, and postprandial fullness for 6 months, as well as erythematous, non-pruritic papules on his back (Fig. 1). Prior to hospital admission, a CT scan ordered by his family doctor had shown bilateral upper lobe-predominant pulmonary fibrosis and diffuse bilateral micronodules with a perilymphatic distribution, hepatomegaly, splenomegaly (20.2 cm), and enlarged mediastinal and paraaortic lymph nodes (Fig. 2). These features were considered highly suggestive of sarcoidosis, while a lymphoproliferative disorder seemed less likely. Besides skin lesions, physical examination revealed a palpable splenic edge 4 cm below the left costal margin, and normal cardiac and pulmonary auscultation; no enlarged lymph nodes were detected.

Initial blood tests showed a serum calcium of 13.0 mg/dL and creatinine of 2.04 mg/dL, both returning to normal levels after intravenous hydration and a single dose of intravenous pamidronate 90 mg. Serum angiotensin-converting enzyme

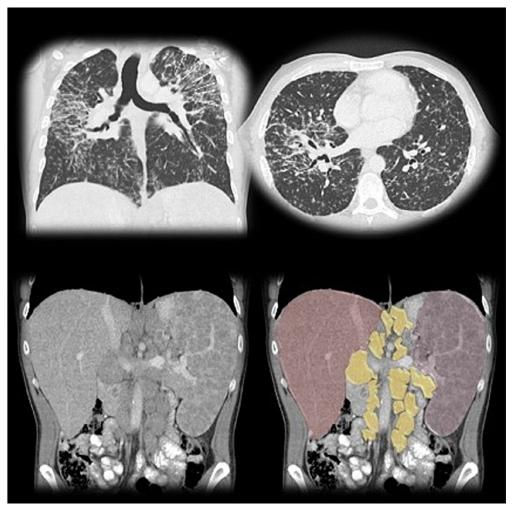

Figure 2: Thoracic CT scan shows perilymphatic irregular nodular thickening, as well as upper lobe-predominant fibrosis (arrows), consistent with stage IV pulmonary sarcoidosis. Abdominal CT scan shows hepatosplenomegaly, with extensive retroperitoneal lymph node enlargement, highlighted in yellow.

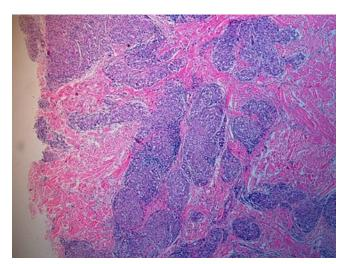

Figure 3: Skin biopsy showing noncaseating granulomatous infiltration in the reticular dermis (hematoxylin and eosin, original magnification x40).

level was 461 U/L (normal <85 U/L), and protein electrophoresis showed a polyclonal gammopathy. Complete blood count, liver function tests, thyrotropin, beta-2 microglobulin and urinalysis were unremarkable, and parathyroid hormone and vitamin D25 levels were low. An interferon-gamma release assay was negative, as was testing for antinuclear antibodies, HIV and hepatitis B and C viruses. Biopsy of a skin lesion revealed noncaseating granulomatous infiltration (Fig. 3), with no acid-fast bacilli detected on Ziehl-Neelsen stain, and a diagnosis of sarcoidosis was established.

On day 6 of hospital admission the patient developed sudden, severe thrombocytopenia, and by day 9 his platelet count had decreased to 13.000x10°/L (Table 1), without haemorrhagic dyscrasia. There was no evidence of infection, nor was he receiving drugs potentially associated with thrombocytopenia. Additional investigation showed a normal peripheral blood smear, and positive serology for *Helicobacter pylori*. A bone marrow biopsy revealed multiple non-necrotizing granulomas (Fig. 4) with negative PAS, Groccott and Ziehl-Neelsen stains, and no evidence of a lymphoproliferative disorder. Bone marrow aspirate showed normal cellularity, with increased megakaryocytes at all maturation stages and slight prominence of juvenile forms, highly suggestive of an immune-mediated process.

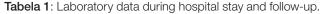

Blood test	Day 1	Day 3	Day 6	Day 9	Day 11	Day 15	Day 29	Day 85
Haemoglobin (x10g/L)	14.3	13.9	14.6	13.6	13.0	13.4	13.9	16.5
Leucocytes (x109/L)	5.90	6.31	5,.51	5.84	6.64	8.24	10.48	10.21
Platelets (x109/L)	257	265	87	13	18	45	121	226
Creatinine (mg/dL)	2.04	2.25	1.79	1.55	1.63	1.21	0.91	0.95
Calcium (mg/dL)	13.0	11.7	11.3	9.9	-	-	8.6	9.7

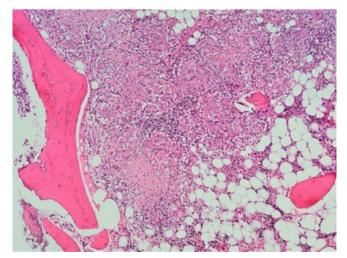

Figure 4: Bone marrow biopsy showing multiple epithelioid granulomas without necrosis, and giant multinucleated cells (hematoxylin and eosin, original magnification x100).

The patient was given intravenous immune globulin 1 g/kg on day 9, followed by methylprednisolone pulses 500 mg/day for three days, after which we started prednisolone 1 mg/kg/day. Platelet count gradually improved to 45.000x10°/L by day 15, and he was discharged. After 3 months of treatment thrombocytopenia resolved completely, and corticosteroid tapering was started; he was also administered therapy for *Helicobacter pylori* eradication. At 18 months of follow-up, he maintains a normal complete blood count on prednisolone 5 mg/day, with no side effects reported.

Discussion

An international consensus⁴ has specified three diagnostic criteria for sarcoidosis: a compatible clinical and radiologic presentation, histologic demonstration of noncaseating granulomas in involved organs, and exclusion of other diseases capable of producing similar findings, all of which were met by our patient, supporting a final diagnosis of pulmonary sarcoidosis, with biopsy-proven cutaneous and bone marrow involvement.

Although well described, the occurrence of thrombocytopenia in sarcoidosis is rare and still poorly characterized, and most of our current knowledge derives from single case reports or small series. In a 1963 series of 145 patients with

sarcoidosis,⁵ 1.9% had thrombocytopenia, defined as a platelet count of less than 100.000x10⁹/L. Similarly, in a 40-year follow-up of 640 consecutive patients with sarcoidosis, 0.9% were reported to have pancytopenia secondary to splenic involvement, and none had isolated low platelet count.⁶

Most of sarcoidosis-related thrombocytopenia cases in the literature were caused by an immune-mediated mechanism. Although numerous autoantibodies can be detected in patients with sarcoidosis, the relationship between this entity and autoimmunity remains unclear.³ The real incidence of ITP in sarcoidosis is yet to be determined, but in a French nationwide epidemiological assessment, sarcoidosis was identified as the cause of ITP in 0.62% of 2882 adult patients.⁷

Bone marrow sarcoidosis has received much less attention, and its incidence may be influenced by ethnicity. The aforementioned cohort study of 640 patients,6 of whom 95.8% were Caucasian, reported bone marrow involvement in 0.3% of cases, at any time during the 40-year follow-up. On the other hand, in the ACCESS study, where 44.2% of the 736 patients were African American, bone marrow infiltration was present in 3.9% of cases, with a higher incidence observed in this subpopulation.8 Latin American studies are also lacking. In a 24-year follow-up of 21 Mexican patients, 23.8% had bone marrow disease,9 possibly indicating a higher frequency of this extrapulmonary manifestation in this ethnicity. Although seemingly quite rare, bone marrow sarcoidosis is probably underdiagnosed, due to low physician awareness, and low incidence of severe cytopenias that could justify bone marrow examination. The increasing use of fluorine-18 fluorodeoxyglucose positron emission tomography as a diagnostic method for inflammatory diseases, including sarcoidosis, 10 may be determinant in establishing the real prevalence of bone marrow involvement.

Interestingly, our patient displayed all three described pathophysiological mechanisms for thrombocytopenia in sarcoidosis. It is possible that both splenic sequestration and bone marrow infiltration may have contributed to the low platelet count; however, the sudden onset and severity of thrombocytopenia, as well as preservation of the other two blood cells lineages, argue against these being the predominant mechanisms. Bone marrow aspirate findings were highly suggestive of an immune-mediated process, 11 and ITP was assumed as the main mechanism. Furthermore, complete response to conventional treatment, and haematological stability after corticosteroid withdrawal, also support the diagnosis.

An association between *Helicobacter pylori* infection and secondary ITP is well established; although the exact mechanism is not yet completely understood, there is growing evidence that eradication therapy may play a role in improving platelet count. ¹² Our patient received eradication therapy after resolution of thrombocytopenia. A contributory role of *Helicobacter pylori* infection seems unlikely, but cannot be completely discarded, given the fact that corticosteroids may be partially effective in this scenario as well. ¹³

There are currently no guidelines for the treatment of sarcoidosis. Most algorithms suggest initiation of corticosteroids in symptomatic patients, followed by tapering over a minimum of 12 months. 14 Regarding sarcoidosis presenting with ITP, several reports have documented a favourable response to treatment either with corticosteroids alone, corticosteroids associated with immune globulin, or other immunosuppressive agents. 3

This case report summarizes what is currently known about the association between sarcoidosis and thrombocytopenia. It also corroborates the limited body of literature that suggests a usually acute and severe onset of ITP in these patients, with satisfactory outcomes in response to standard management. Severe bleeding and death are uncommon, and long-term prognosis is generally good. Otherwise, unexplained cytopenias in sarcoidosis should prompt bone marrow examination, since granulomatous infiltration, albeit rare, may be present. Future intervention and follow-up studies will improve our understanding of sarcoidosis-related thrombocytopenia.

Acknowledgement

The authors would like to thank Dr. Ana Maria Cordeiro (Radiology department), for her help with CT scan images.

Declaração de Contribuição

MM – Elaboração do manuscrito, revisão crítica e aprovação final JP, AC, MBJ - Revisão crítica e aprovação final MR – Contribuição intelectual, revisão crítica e aprovação final Todos os autores aprovaram a versão final a ser submetida.

Contributorship Statement

MM – Preparation of the manuscript, critical review, and final approval JP, AC, MBJ - Critical review and final approval MR - Intellectual contribution, critical review, and final approval All authors approved the final draft.

Responsabilidades Éticas

Conflitos de Interesse: Os autores declaram a inexistência de conflitos de interesse na realização do presente trabalho.

Fontes de Financiamento: Não existiram fontes externas de financiamento para a realização deste artigo.

Confidencialidade dos Dados: Os autores declaram ter seguido os protocolos da sua instituição acerca da publicação dos dados de doentes.

Consentimento: Consentimento do doente para publicação obtido.

Proveniência e Revisão por Pares: Não comissionado; revisão externa por

pares.

Ethical Disclosures

Conflicts of interest: The authors have no conflicts of interest to declare. Financing Support: This work has not received any contribution, grant or scholarship

Confidentiality of Data: The authors declare that they have followed the protocols of their work center on the publication of data from patients.

Patient Consent: Consent for publication was obtained.

TROMBOCITOPENIA IMUNE: UMA MANIFESTAÇÃO HEMATOLÓGICA RARA DE SARCOIDOSE

Provenance and Peer Review: Not commissioned; externally peer reviewed.

© Autor (es) (ou seu (s) empregador (es)) e Revista SPMI 2022. Reutilização permitida de acordo com CC BY-NC. Nenhuma reutilização comercial. © Author(s) (or their employer(s)) and SPMI Journal 2022. Re-use permitted under CC BY-NC. No commercial re-use.

Correspondence / Correspondência:

Manuel Monteiro - manuel.montr@gmail.com
Unidade Funcional Medicina 1.2, Hospital de São José, Centro Hospitalar
Universitário de Lisboa Central, Lisboa, Portugal
R. José António Serrano, 1150-199 Lisboa

Recebido / Received: 2022/03/20 Aceite / Accepted: 2022/04/22 Publicado / Published: 2022/12/19

REFERENCES

- Jersild M. The syndrome of Heerfordt (uveo-parotid fever), a manifestation of Boeck's sarcoid. Acta Med Scand. 1938;97:322-8
- Mahévas M, Le Page L, Salle V, Lescure FX, Smail A, Cevallos R, et al. Thrombocytopenia in sarcoidosis. Sarcoidosis Vasc Diffuse Lung Dis. 2006;13:229-35.
- Mahévas M, Chiche L, Uzunhan Y, Khellaf M, Morin AS, Le Guenno G, et al. Association of sarcoidosis and immune thrombocytopenia: presentation and outcome in a series of 20 patients. Medicine. 2011;90:269-78. doi: 10.1097/MD.0b013e31822618b3.
- Statement on sarcoidosis. Joint Statement of the American Thoracic Society (ATS), the European Respiratory Society (ERS) and the World Association of Sarcoidosis and Other Granulomatous Disorders (WASOG) adopted by the ATS Board of Directors and the ERS Executive Comittee, February 1999. Am J Respir Crit Care Med. 1999;160:736.

- Mayock RL, Bertrand P, Morrison CE, Scott JH. Manifestations of sarcoidosis. Analysis of 145 patients, with a review of nine series selected from the literature. Am J Med. 1963;35:67-89. doi: 10.1016/0002-9343(63)90165-7.
- Mañá J, Rubio-Rivas M, Villalba N, Marcoval J, Iriarte A, Molina-Molina M, et al. Multidisciplinary approach and long-term follow-up in a series of 640 consecutive patients with sarcoidosis: Cohort study of a 40-year clinical experience at a tertiary referral center in Barcelona, Spain. Medicine. 2017;96:e7595. doi: 10.1097/MD.000000000007595.
- Moulis G, Palmaro A, Montastruc JL, Godeau B, Lapeyre-Mestre M, Sailler L. Epidemiology of incident immune thrombocytopenia: a nationwide population-based study in France. Blood. 2014;124:3308-15. doi: 10.1182/ blood-2014-05-578336.
- Baughman RP, Teirstein AS, Judson MA, Rossman MD, Yeager H Jr, Bresnitz EA, et al. Clinical characteristics of patients in a case control study of sarcoidosis. Am J Respir Crit Care Med. 2001;164:1885-9. doi: 10.1164/ airccm.164.10.2104046.
- Carrillo-Pérez DL, Apodaca-Cháveza El, Carrillo-Maravilla E, Mejía-Ávila M, Hernández-Oropeza JL, Reyes E, et al. Sarcoidosis: a single hospital-based study in a 24-year period. Rev Invest Clin. 2015;67:33-8.
- Matsuda N, Iida S, Ogino Y, Saito N, Yasutake M. Bone Marrow Sarcoidosis with Pancytopenia and Renal Failure Presenting as Fever of Unknown Origin: The Pivotal Role of 18F-FDG in Lesion Detection. J Nippon Med Sch. 2021;88:145-8. doi: 10.1272/inms.JNMS.2021 88-307.
- Purohit A, Aggarwal M, Singh PK, Mahapatra M, Seth T, Tyagi S, et al. Re-evaluation of Need for Bone Marrow Examination in Patients with Isolated Thrombocytopenia Contributors. Indian J Hematol Blood Transfus. 2016;32:193-6. doi: 10.1007/s12288-015-0533-2.
- Ihtesham A, Maqbool S, Nadeem M, Bilawal Abbas Janjua M, Sundus O, Bakht Naqqash A, et al. Helicobacter pylori induced Immune Thrombocytopenic Purpura and perspective role of Helicobacter pylori eradication therapy for treating Immune Thrombocytopenic Purpura. AIMS Microbiol. 2021;7:284-303. doi: 10.3934/microbiol.2021018.
- Hill LJ, Tung EE. From prednisone to pylori: a case of Helicobacter pylori-induced chronic immune thrombocytopenia. BMJ Case Rep. 2014;2014:bcr2014205786. doi: 10.1136/bcr-2014-205786.
- Gerke AK. Treatment of Sarcoidosis: A Multidisciplinary Approach. Front Immunol. 2020;11:545413. doi: 10.3389/fimmu.2020.545413.