

# Múltiplas Úlceras Necróticas numa Doente com Síndrome de Felty

Amoedo P<sup>1</sup>, Rato M<sup>2</sup>, Cruz MJ<sup>1</sup>, Baudrier T<sup>1</sup>

<sup>1</sup>Department of Dermatology and Venereology, Centro Hospitalar Universitário de São João EPE, Porto, Portugal

<sup>2</sup>Department of Rheumatology, Centro Hospitalar Universitário de São João EPE, Porto, Portugal

**PALAVRAS-CHAVE** – Artrite Reumatoide/complicações; Síndrome de Felty; Úlcera da Pele.

## Dermatology Quiz

### Multiple Necrotic Ulcers in a Patient with Felty Syndrome

**KEYWORDS** – Arthritis, Rheumatoid/complications; Felty Syndrome; Skin Ulcer.

#### CASE REPORT

A 45-year-old female with a 13-year history of rheumatoid arthritis (RA) recently developed neutropenia and enlarged spleen encompassing the diagnosis of Felty syndrome (FS) and was under treatment with prednisolone, 15 mg/day. She was readmitted due to neutropenic fever (38.2°C) associated with asthenia, odynophagia, cough and non-painful, non-pruritic, cutaneous lesions on the face, trunk and limbs that started as blisters and evolved into crusts within two to three days.

Laboratory analysis showed worsening of neutropenia (3.20 neutrophils x 10<sup>9</sup>/L) and high C-reactive protein (230 mg/L). Thorax X-ray was normal. An upper tract infection was assumed and empirical antibiotic treatment with amoxicillin/clavulanic acid plus azithromycin was started.

Two days later, due to progressive worsening, she was observed by dermatology. She had several non-painful ulcers with a central black eschar surrounded by an erythematous halo (Fig.s 1A and 1B). The antibiotic was switched



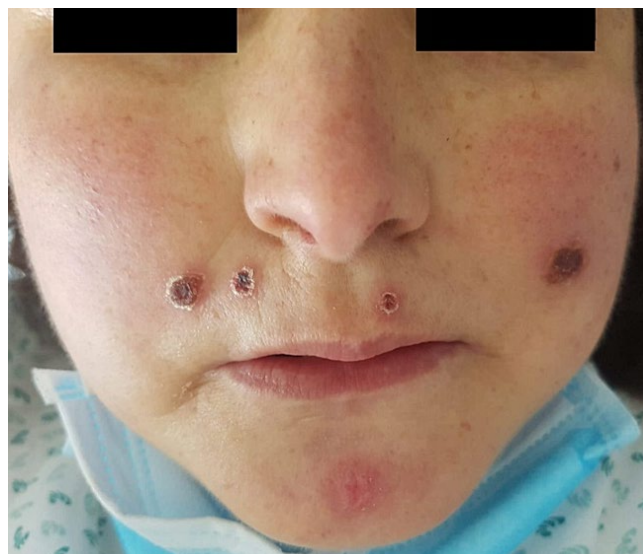

**Figure 1A** - Ulcerated lesions with black eschar on the face.

**Correspondência:** Patrícia Amoedo  
Serviço de Dermatologia  
Centro Hospitalar Universitário de São João EPE  
Alameda Prof. Hernâni Monteiro  
4200-319 Porto, Portugal  
**E-mail:** amoedo.p.patricia@gmail.com  
**DOI:** <https://dx.doi.org/10.29021/spdv.78.4.1259>

**Recebido/Received**  
2020/07/26

**Aceite/Accepted**  
2020/08/15

**Publicado/Published**  
2020/12/29

© Autor (es) (ou seu (s) empregador (es)) 2020 Revista SPDV. Reutilização permitida de acordo com CC BY-NC. Nenhuma reutilização comercial.

© Author(s) (or their employer(s)) 2020 SPDV Journal. Re-use permitted under CC BY-NC. No commercial re-use.

## Qual o Seu Diagnóstico?

to piperacillin/tazobactam (4.5 g i.v. every 6 hours;) with rapid clinical and analytical improvement and complete healing in 7 days (Fig.s 2A and 2B).

Skin and sputum cultures were positive for *Pseudomonas aeruginosa*, but blood and urine cultures were negative.

Further laboratory evaluation, namely, serological markers to hepatitis B and C, HIV, syphilis, cytomegalovirus, Epstein-Barr virus and parvovirus B19, protein electrophoresis, flow cytometry and bone marrow biopsy were negative.



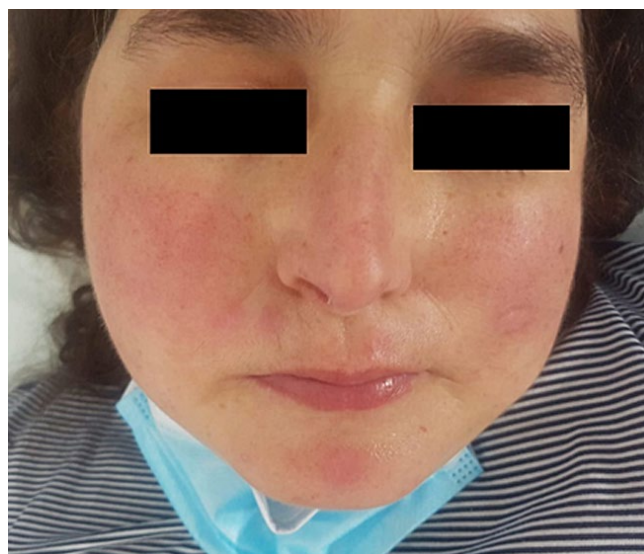

**Figure 2A** - Face lesions healed after 7 days of treatment.



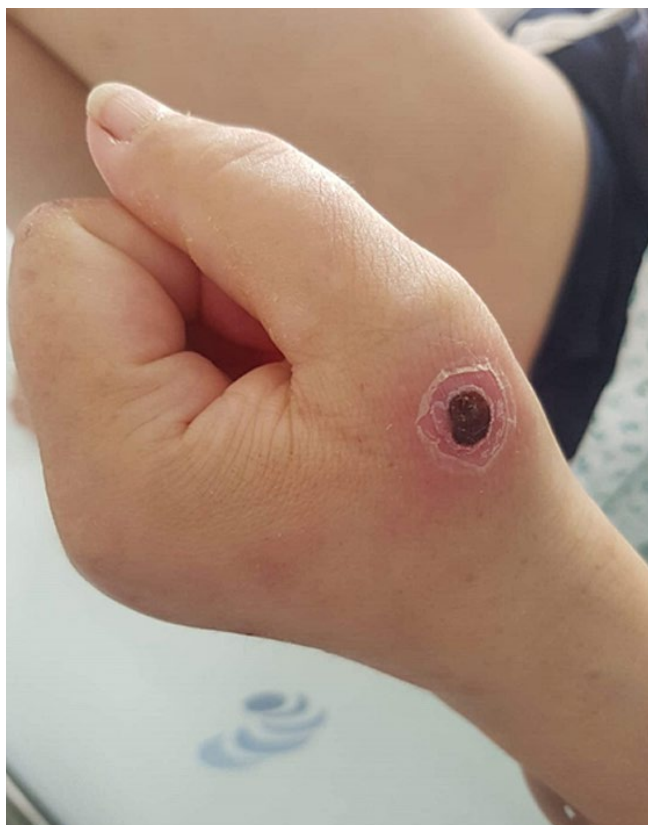

**Figure 1B** - Ulcerated lesion with black eschar on the left hand.



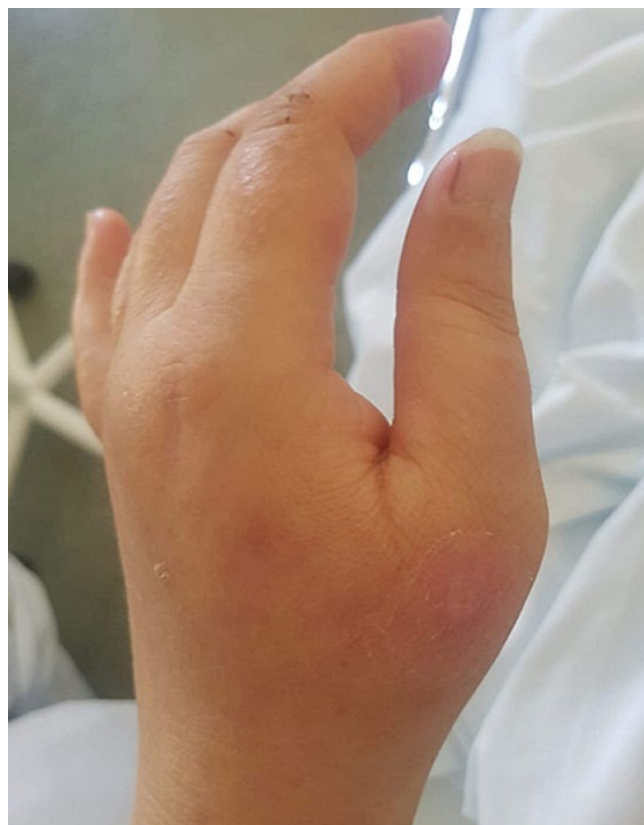

**Figure 2B** - Hand lesion healed after 7 days of treatment.

### WHAT IS YOUR DIAGNOSIS?

#### ECTHYMA GANGRENOSUM

Ecthyma gangrenosum (EG) is an uncommon cutaneous infection, most often seen in immunocompromised patients. Classically, EG is caused by *Pseudomonas aeruginosa*, an opportunistic agent and one of the leading causes of nosocomial infections, but other bacterial and fungal agents have also been described.<sup>1,2</sup>

Cutaneous lesions commonly begin as a painless red macule that evolves to a papule, then to an haemorrhagic bullae that ruptures, forming a gray-black eschar with an erythematous halo. The most affected sites are axilla, extremities, gluteal and anogenital areas. The face is rarely affected.<sup>1,2</sup>

Two clinical forms are described: septic, with hematogenous spread from colonized gastrointestinal, genitourinary or respiratory tracts, and localized, that can result from direct inoculation of the skin or undetected low-grade transient bacteraemia. Multiple lesions suggest hematogenous dissemination, whereas solitary lesions usually result from direct skin inoculation.<sup>1,2</sup>

Our patient had a recent diagnosis of FS, a rare, severe extra-articular manifestation of RA, characterized by neutropenia and splenomegaly.<sup>1,3</sup> Although blood cultures were negative, in our case the presence of multiple disperse lesions suggests a transient bacteraemia.<sup>2,5</sup> Respiratory symptoms and isolation of *Pseudomonas* in sputum suggests a respiratory origin. In this case, an upper respiratory infection was initially assumed because of the mild symptoms and normal X-ray, however isolation of *Pseudomonas* may suggest a lower infection.<sup>4</sup> Although no biopsy was performed, the characteristic lesions and the excellent response to treatment support our diagnosis.<sup>5</sup>

Our case illustrates an atypical presentation of ecthyma gangrenosum, with multiple disperse lesions, including the face, without confirmed bacteraemia. Also noteworthy was the isolation of *Pseudomonas aeruginosa* in the sputum without radiologic evidence of pneumonia. This highlights the importance of the evaluation of cutaneous lesions, as they were the main key to the correct diagnosis and appropriate treatment. FS is associated with several dermatological manifestations, however, to our knowledge, there are no reports of EG in these patients.

**Conflitos de interesse:** Os autores declaram a inexistência de conflitos de interesse na realização do presente trabalho.

**Fontes de financiamento:** Não existiram fontes externas de financiamento para a realização deste artigo.

**Confidencialidade dos dados:** Os autores declaram ter seguido os protocolos da sua instituição acerca da publicação dos dados de doentes.

**Consentimento:** Consentimento do doente para publicação obtido.

**Proveniência e revisão por pares:** Não comissionado; revisão externa por pares.

**Conflicts of interest:** The authors have no conflicts of interest to declare.

**Financing support:** This work has not received any contribution, grant or scholarship.

**Confidentiality of data:** The authors declare that they have followed the protocols of their work center on the publication of data from patients.

**Patient Consent:** Consent for publication was obtained.

**Provenance and peer review:** Not commissioned; externally peer reviewed

 ORCID

Amoedo P

<https://orcid.org/0000-0003-0354-7127>

Rato M

<https://orcid.org/0000-0002-5037-1016>

Cruz MJ

<https://orcid.org/0000-0001-7735-944X>

Baudrier T

<https://orcid.org/0000-0003-2474-0559>

#### REFERENCES

1. Zanella A, Faure C, Merle C, Charollais R, Aubin F. Localized ecthyma gangrenosum without sepsis in a neutropenic patient with a myelodysplastic syndrome—Refractory anemia with excess blasts type 2. *Clin Case Rep.* 2019;7:1754-6. doi: 10.1002/ccr3.2314.
2. Jose A. Rodriguez, Paula A. Eckardt, Juan C. Lemos-Ramirez, Jianli Niu. Ecthyma Gangrenosum of Scrotum in a Patient with Neutropenic Fever: A Case Report. *Am J Case Rep.* 2019; 20:1369-72. doi: 10.12659/AJCR.917443.
3. Nimri D, Abdallah M A, Waqas Q, Abdalla A, Tantoush H. Severe Neutropenia Complicated with Necrotizing Fasciitis Unveils a Diagnosis of Rheumatoid Arthritis: A Case Report. *Cureus.* 2019;11:e4079. doi: 10.7759/cureus.4079.
4. Golovkine G, Reboud E, Huber P. *Pseudomonas aeruginosa* Takes a Multi-Target Approach to Achieve Junction Breach [published correction appears in *Front Cell Infect Microbiol.* 2018;8:52]. *Front Cell Infect Microbiol.* 2018; 7:532. doi:10.3389/fcimb.2017.00532
5. Bozkurt I, Yuksel EP, Sunbul M. Ecthyma gangrenosum in a previously healthy patient. *Indian Dermatol Online J.* 2015; 6:336-8. doi:10.4103/2229-5178.164479