

CASE REPORT

Paracoccidioidomycosis in an Elderly Simulating Cholangiocarcinoma

Paracoccidioidomicose em Idosa Simulando Colangiocarcinoma

Received/Recebido
2021/02/23Accepted/Aceite
2021/04/25Published/Publicado
2021/09/30Isabela A Guerra^{1*}, Hisabella LP Simões¹, Annair F Valle¹, Maria Christina MN Castañón²¹Dermatology, Federal University of Juiz de Fora Teaching Hospital - Juiz de Fora, Brazil.²Dermatopatologia, Morphology Department - ICB - Federal University of Juiz de Fora - Juiz de Fora, Brazil.

ABSTRACT – Paracoccidioidomycosis, the most prevalent deep mycosis in Latin America, is caused by dimorphic species of the genus *Paracoccidioides*, affects predominantly male rural workers between 30-50 years of age and is an important cause of morbidity and mortality. It can present in two clinical forms: acute/subacute or chronic. In rare cases paracoccidioidomycosis may simulate neoplasia and must be considered as a differential diagnosis of intra-abdominal tumors in endemic areas.

We report an exuberant case of subacute paracoccidioidomycosis in an elderly lady, although it is more frequent in the juvenile form. Multiple facial skin lesions were associated with a wasting syndrome and extensive adenopathy including in the hepatic area, causing bile duct dilatation simulating a cholangiocarcinoma. Skin histopathology was diagnostic and antifungal treatment allowed complete resolution of cutaneous and systemic lesions, thus highlighting the merit of the dermatologist, who was fundamental for the conclusive diagnosis and institution of specific therapy, resulting in a favorable outcome.

KEYWORDS – Cholangiocarcinoma; Paracoccidioidomycosis.

RESUMO – Paracoccidioidomicose, micose profunda mais prevalente na América Latina, causada por fungos dimórficos do gênero *Paracoccidioides*, afeta predominantemente homens trabalhadores rurais entre 30 e 50 anos de idade e é uma importante causa de morbimortalidade. Pode se apresentar de duas formas: aguda/subaguda ou crônica. Em raros casos, a paracoccidioidomicose pode simular neoplasia e deve ser considerada como diagnóstico diferencial de tumor intra-abdominal nas áreas endêmicas.

Reportamos um caso exuberante de paracoccidioidomicose subaguda em uma mulher idosa, embora essa apresentação seja mais frequente na forma juvenil. Múltiplas lesões cutâneas na face estavam associadas à síndrome consumptiva e extensas adenopatias incluindo região hepática, causando dilatação do ducto biliar e simulando um colangiocarcinoma. A histopatologia da pele foi diagnóstica e o tratamento antifúngico permitiu a completa resolução das lesões cutâneas e sistêmicas, o que enaltece o mérito do dermatologista, que foi fundamental para o diagnóstico conclusivo e instituição de terapia específica, resultando em desfecho favorável.

PALAVRAS-CHAVE – Colangiocarcinoma; Paracoccidioidomicose.

INTRODUCTION

Paracoccidioidomycosis (PCM) is a systemic granulomatous mycosis, endemic in Latin America.¹ In Brazil, it is the leading cause of hospitalizations and death among all systemic mycoses in immunocompetent patients and an important cause of morbidity.² The prevalence of infection by *P. brasiliensis* in endemic areas can reach 50%-75% of the adult population but only about 2% develop clinical manifestations.³ It presents in two major forms: acute/subacute (varying from 5% to 25% of the cases), affecting mostly children and young adults, frequently compromising the reticuloendothelial system, with enlarged lymph nodes in superficial and deep chains, associated with liver, spleen and bone involvement; and a chronic form (74% to 96% of the cases), involving predominantly adult males, which can be unifocal or multifocal, affecting usually lungs, oropharyngeal mucosa and skin.⁴ We report an unusual case of subacute paracoccidioidomycosis in an elderly patient with abdominal involvement mimicking cholangiocarcinoma.

CASE REPORT

A 77 year-old female patient, resident in an urban area, smoker, with no known comorbidities, reported a cutaneous facial lesion for 4 months, associated with weight loss (10 kg), afternoon fever, weakness, anorexia, nausea, abdominal discomfort and, for the preceding two weeks also choluria, fecal colia and jaundice, with no respiratory symptoms. Dermatological examination revealed a plaque with irregular erythematous verrucous borders and central atrophy occupying almost the entire forehead (Figs 1-2), plaques with a verrucous surface on the right supercilium and paranasal region, measuring about 2 cm each, and grouped erythematous and violaceous papules in the left zygomatic region (Fig. 3). No mucosal lesions were observed. On physical examination, the patient was emaciated (28 kg), jaundiced, with painless, mobile and fibroelastic enlarged lymph nodes on the cervical and left supraclavicular regions, one of them with spontaneous fistulization

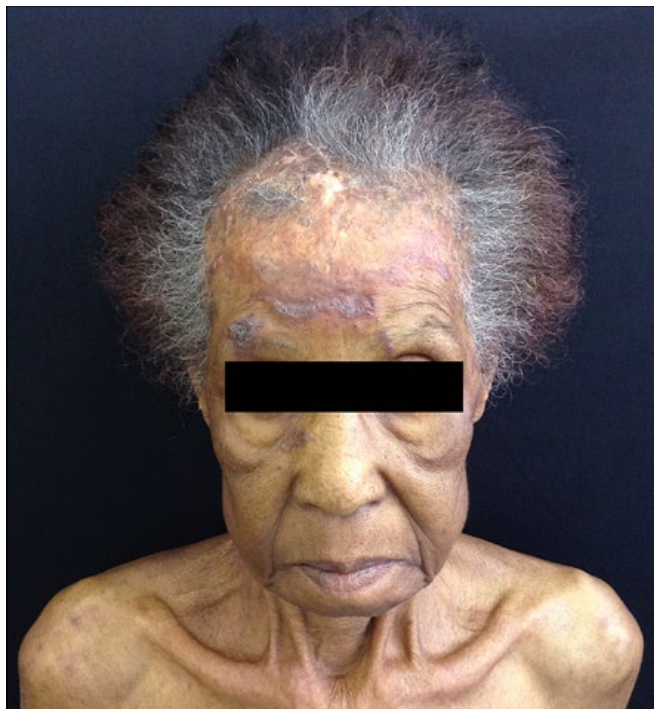

Figure 1 - Emaciated and jaundiced patient with multiple cutaneous lesions on her face.

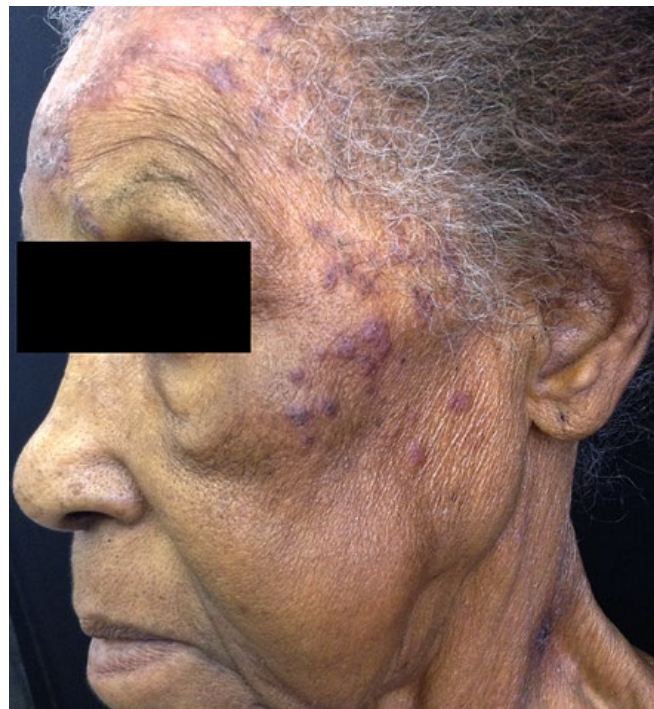

Figure 3 - Erythematoviolaceous papules grouped in the left zygomatic region.

of one cervical area (Fig. 4), but no masses or visceromegaly on abdominal palpation.

The hypotheses of paracoccidioidomycosis, lupus vulgaris, sarcoidosis and paraneoplastic syndrome were raised, and the patient was admitted for diagnostic investigation. Laboratory tests showed anemia, hypoalbuminemia, high total bilirubin (9.02 mg/dL), alkaline phosphatase (2517 mg/dL) and gamma-glutamyl transferase (889 mg/dL), configuring cholestatic jaundice. Serologies for HIV, syphilis and hepatitis B and C were negative and eosinophilia was not found. Chest and

abdominal tomography revealed centrilobular emphysema and enlarged axillary and left clavicular lymph nodes, solid tissue thickening and marked dilation of intrahepatic bile ducts, in addition to lymph node enlargement affecting the porto-cavo-aortic space, periceliac and left

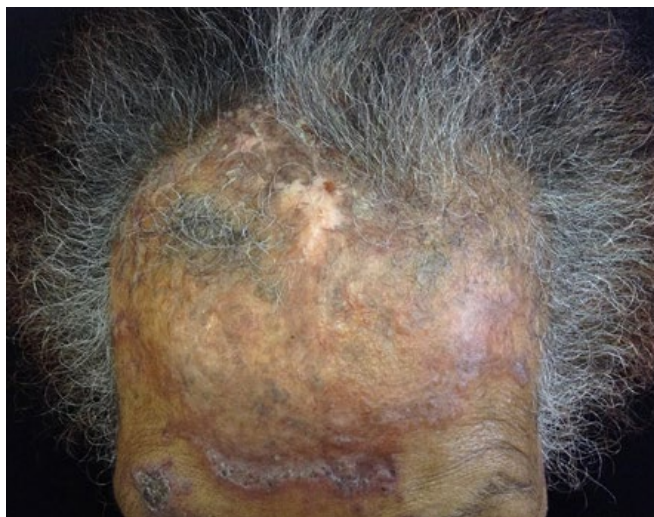

Figure 2 - Plaque with irregular erythematous scaly edges with central atrophy occupying almost the entire forehead, extending to the scalp.

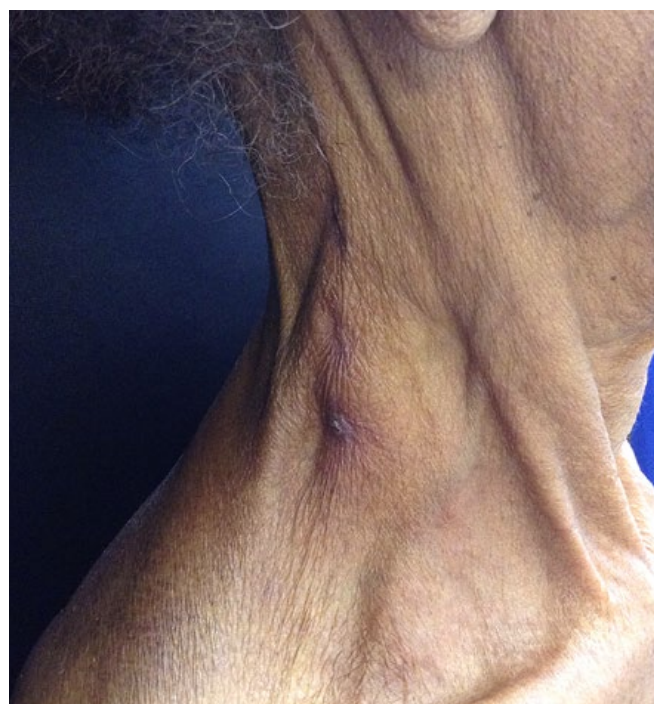

Figure 4 - Enlarged cervical lymph node with a crust in a fistulization orifice.

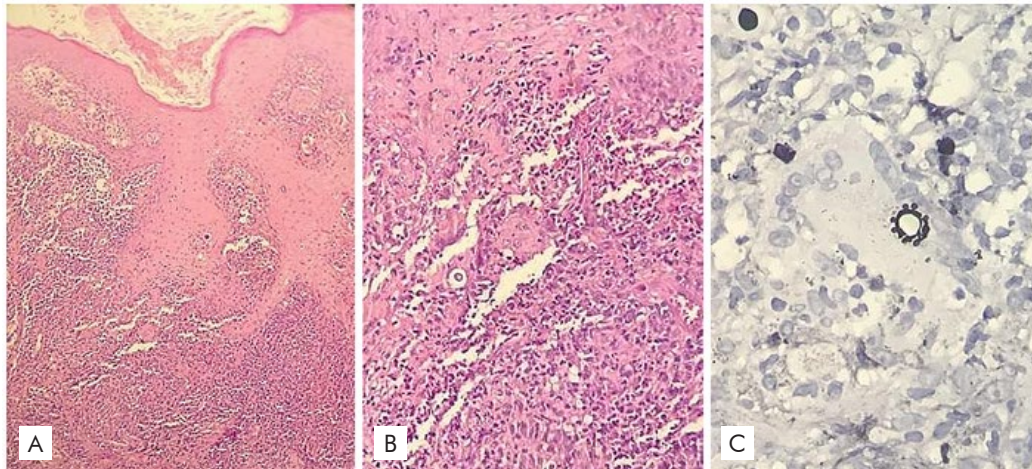

Figure 5 - (A) Pseudoepitheliomatous hyperplasia with microabscess intraepidermal and intense mixed and diffuse dermal inflammatory infiltrate (HE 200x); (B): Presence of rounded structures with refringent and thick walls, giving the appearance of a double contour (HE 400x); (C) Inside a multinucleated giant cell is a fungal cell exhibiting multiple peripheral budding distributed over the whole surface, an appearance known as "marine pilot's wheel" (Grocott 400x).

ileocolic chains, some with necrotic centers. Tumor markers CEA and CA 19.9 were both negative, and cholangioresonance performed with the support of gastroenterology, showed a marked dilation of intrahepatic bile ducts due to a poorly delimited stenosing tissue formation occupying the lumen of the common hepatic duct and extending to the right and left hepatic ducts, suggesting the possibility of cholangiocarcinoma.

Mycological examination (direct and culture) of a skin lesion fragment was negative and cutaneous histopathology revealed pseudoepitheliomatous hyperplasia, with neutrophilic intraepidermal microabscesses and intense mixed and diffuse dermal inflammatory infiltrate (Fig. 5A), permeated by round structures with a double refringent wall with single or multiple peripheral buds, some located inside multinucleated giant cells (Figs 5B and C), compatible with paracoccidioidomycosis. Serology for *Paracoccidioides* spp. was negative with the double immunodiffusion test.

Treatment with amphotericin B deoxycholate (0.7 mg/kg/day) was started, but suspended after 4 days due to worsening renal function. Itraconazole was then introduced at a dose of 400 mg/day. Despite the suspicion of neoplasia of the biliary tract, after 15 days of itraconazole, the patient progressed with a weight gain of 3 kg, clinical and laboratory improvement, significant involution of adenopathies and skin lesions, corroborating the diagnosis of paracoccidioidomycosis. Due to the excellent response to antifungal treatment, an intra-abdominal biopsy, although indicated, was suspended.

After 30 days of hospitalization, the patient was discharged for outpatient follow-up, with sulfamethoxazole-trimethoprim (800/160 mg) twice daily for 12 months. There was full weight gain and complete regression of skin lesions three months after starting treatment (Fig. 6). Chest radiography and abdominal ultrasound were performed at the end of treatment, which were within normal limits, whereas the serological test for *Paracoccidioides* spp infection remained negative.

DISCUSSION

PCM is one of the most important deep mycoses in Latin America originally described by Adolfo Lutz in 1908.⁵ It affects mostly

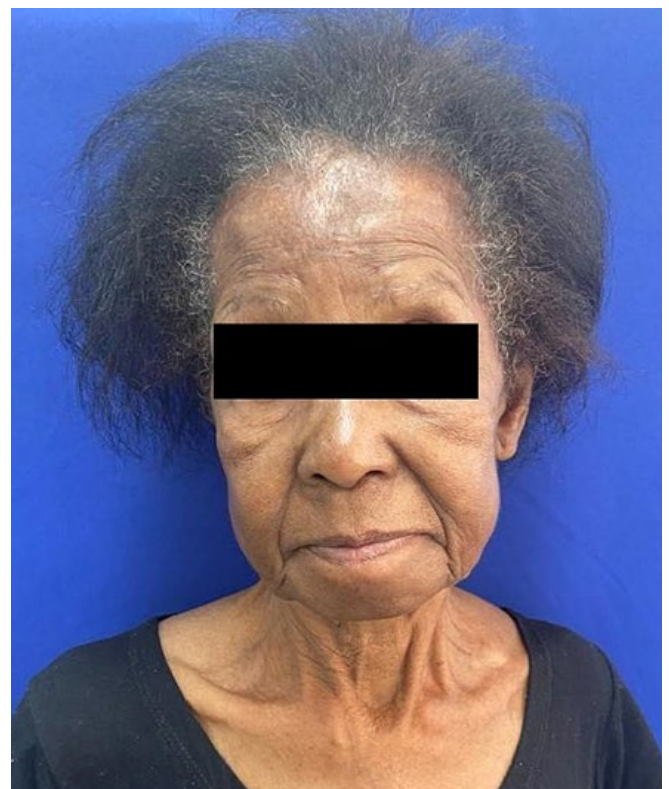

Figure 6 - Patient with complete resolution of skin lesions after 2 years of follow-up.

male individuals during their most productive age, between 30-50 years,^{3,6} with higher prevalence among rural workers and gardeners.^{7,8} In addition, alcoholics, smokers and immunosuppressed people have a higher risk of developing the disease, mainly in its severe forms.^{9,10}

The disease is caused by the dimorphic fungi *Paracoccidioides brasiliensis* and *P. lutzii*, which at room temperature (4°C to

28°C) present the mycelial form and at 37°C develop as a yeast.⁷ The infection is acquired via the inhalation of infective propagules, present in the soil of endemic areas.^{2,4} In the lungs, they are transformed into yeast cells that cause infection and can spread to other tissues through the lymphatic and hematogenous routes.⁸ The higher prevalence among men seems associated the presence of estrogen receptors in the fungus wall, capable of blocking the transformation of mycelia into the infecting yeast form, which explains similar prevalence between genders in the first and after the sixth decades of life.^{7,8}

Acute/subacute paracoccidioidomycosis classically occurs in young patients of both sexes, predominantly in children and adolescents. Eventually it may affect individuals up to 35 years old.^{6,11} It is characterized by compromising the reticuloendothelial system, generating adenomegaly and hepatosplenomegaly, and by causing osteoarticular and cutaneous lesions.⁵ Lymph node involvement affects predominantly the cervical, axillary and inguinal chains, and fistulization may occur.³ In the literature, the frequency of organs involved is as follows: lymph nodes, digestive tract, liver, spleen, bones, joints and the skin.² Pulmonary involvement is rare. Constitutional symptoms like fever, anorexia and weight loss occur frequently.⁴

Skin lesions include papules, plaques, crusts and acneiform lesions, affecting mainly the cephalic segment.^{6,8} Nodular and verrucous lesions with or without ulceration may occur.⁶ Multiple lesions of the papular-acneiform type suggest hematogenous dissemination of fungus and reflect the severity of the disease.⁸ In the acute/subacute type, mucosal lesions are rare, but papulo-erosive lesions with hemorrhagic dots (mulberry-like appearance) may be present in oral and nasal mucosa.^{3,9,11}

Abdominal involvement in PCM is normally seen in the subacute form, with a wide variety of clinical manifestations, including nausea, vomiting, weight loss, weakness, pruritus, jaundice, choloria, fecal acholia, ascites, abdominal pain and hepatosplenomegaly.^{5,12,13} Jaundice in PCM is reported as a severe and late manifestation of the disease, which is associated with a poor prognosis.¹³ It is normally caused by extrinsecal compression of the common bile duct by lymph nodes.⁷ The enlarged intra-abdominal lymph nodes may coalesce, producing solid masses, which mimic intra-abdominal tumors, as in our case.^{4,13} Although not endemic in Northern hemisphere, it should be included in the differential diagnosis of abdominal masses, mainly in patients that have had previous exposure in an endemic area.¹³

The gold standard for the diagnosis of PCM is the finding of fungal elements suggestive of *Paracoccidioides* spp. through the examination of fresh sputum or other clinical specimens (lesion sample, lymph node aspiration), culture or biopsy fragment from affected organs.^{3,4,6} According to Moreto *et al*, sensitivity for direct tissue exam is 74.5%,¹⁴ while Marques suggests that sensitivity of culture from biopsy fragments is about 37.5%.¹⁰ Both describe the higher diagnostic accuracy of histopathology (positive in 96% to 100% of the cases).^{10,14} These facts may explain the negative mycological examination of our patient, while the fungus visualization was positive in histopathology.

Common histopathological cutaneous findings are epidermal pseudoepitheliomatous hyperplasia with intraepidermal microabscesses. The dermis shows a suppurative granulomatous infiltrate with epithelioid and multinucleated giant cells in association with a mixed acute inflammatory infiltrate. Spores can be found inside giant cells or free in the infiltrate.^{3,15} In the direct mycological

and histopathological examinations, *P. brasiliensis* is observed in its yeast form as a rounded structure, with a double contour and thick wall with single or multiple budding, presenting a pilot's wheel appearance.^{3,9}

Serological tests can be used in the diagnosis and in the evaluation of response to treatment. Double immunodiffusion is the most recommended method,⁴ due to its high specificity (about 100%), but false-negative results are not rare due to a sensitivity of 85% to 90%.¹⁶ In the reported case, serologies were negative, demonstrating the superiority of the fungus detection in histopathology in relation to serological tests.¹⁰

Paracoccidioides spp are susceptible to most systemic antifungal agents. Itraconazole at a dose of 200 mg daily is the treatment of choice for patients with mild to moderate forms of PCM, for 9-18 months. As an alternative, sulfamethoxazole-trimethoprim is the most used drug. For severe forms amphotericin B is recommended, but requires maintenance treatment with itraconazole or sulfamethoxazole-trimethoprim.^{4,9} Cure criteria are based on clinical, radiological and laboratory improvement.^{3,4}

Thus, we report a case of PCM with an exuberant presentation at an unusual age and gender, in which the abdominal involvement simulated a neoplasia of the biliary tract. The importance of the dermatologist is highlighted, who conducted the investigation based on clinical suspicion, in a minimally invasive way, obtaining the conclusive diagnosis of a serious systemic disease through the histopathological study of skin biopsy.

Conflicts of Interest: The authors have no conflicts of interest to declare. **Financing Support:** This work has not received any contribution, grant or scholarship. **Confidentiality of Data:** The authors declare that they have followed the protocols of their work center on the publication of data from patients. **Patient Consent:** Consent for publication was obtained. **Provenance and Peer Review:** Not commissioned; externally peer reviewed.

Conflitos de Interesse: Os autores declaram a inexistência de conflitos de interesse na realização do presente trabalho. **Fontes de Financiamento:** Não existiram fontes externas de financiamento para a realização deste artigo. **Confidencialidade dos Dados:** Os autores declaram ter seguido os protocolos da sua instituição acerca da publicação dos dados de doentes. **Consentimento:** Consentimento do doente para publicação obtido. **Proveniência e Revisão por Pares:** Não comissionado; revisão externa por pares.

ORCID

Isabela A Guerra: <https://orcid.org/0000-0001-5578-3813>
Hisabella LP Simões: <https://orcid.org/0000-0001-7746-6405>
Annair F Valle: <https://orcid.org/0000-0003-4326-0219>
Maria CMN Castañon: <https://orcid.org/0000-0002-2995-1761>

Corresponding Author: Isabela Alves Guerra

Address: Department of Dermatology of the Federal University of Juiz de Fora Teaching Hospital (HU-UFJF)
Av. Eugênio do Nascimento Street, S/N – Juiz de Fora – CEP: 36035-390 – Minas Gerais, Brazil
E-mail: isabelaguerra90@gmail.com

© Author(s) (or their employer(s)) 2021 SPDV Journal. Re-use permitted under CC BY-NC. No commercial re-use.

© Autor (es) (ou seu (s) empregador (es)) 2021 Revista SPDV. Reutilização permitida de acordo com CC BY-NC. Nenhuma reutilização comercial.

REFERENCES

1. Rocha-Silva F, Guimarães CF, de Oliveira Júnior ER, de Figueiredo SM, Caligiorne RB. Disseminated paracoccidioidomycosis prediagnosed as neoplasm: An important

- challenge in diagnosis using rt-PCR. *Med Mycol Case Rep.* 2017;19:1-5. doi: 10.1016/j.mmcr.2017.09.003.
2. de Macedo PM, Almeida-Paes R, Freitas DF, Varon AG, Paixão AG, Romão AR, et al. Acute juvenile Paracoccidioidomycosis: A 9-year cohort study in the endemic area of Rio de Janeiro, Brazil. *PLoS Negl Trop Dis.* 2017;11:e0005500. doi: 10.1371/journal.pntd.0005500.
3. Prohmann CM, Dantas CA, e Silva LB, Gatti RF, Machado TM, Antônio JR. Paracoccidioidomycosis with lymphonodal and mucous involvement - case report. *Rev Soc Port Dermatol Venereol.* 2017;75:283-7. doi: 10.29021/spdv.75.3.818.
4. Shikanai-Yasuda MA, Mendes RP, Colombo AL, Telles FQ, Kono A, Paniago AM, et al. Brazilian guidelines for the clinical management of paracoccidioidomycosis. *Rev Soc Bras Med Trop.* 2017;50:715-40. doi: 10.1590/0037-8682-0230-2017.
5. Steinbrück K, Fernandes R. Biliary paracoccidioidomycosis: an unusual infection simulating malignant neoplasm. *Ann Hepatol.* 2019;18:258-262. doi: 10.5604/01.3001.0012.7935.
6. Bernardes Filho F, Sgarbi I, Silva Domingos FS, Sampaio RC, Queiroz RM, Fonseca SN, et al. Acute paracoccidioidomycosis with duodenal and cutaneous involvement and obstructive jaundice. *Med Mycol Case Rep.* 2018;20:21-2. doi: 10.1016/j.mmcr.2018.01.005.
7. Góes AM, Silva LS, Araújo SA, da Cruz SG, Siqueira WC, Pedrosa ER. Paracoccidioidomycosis disease (Lutz-Splendore-Almeida): etiology, epidemiology, and pathogenesis. *Rev Med Minas Gerais.* 2014;24:58-63. doi: 10.5935/2238-3182.20140009.
8. Fortes MRP, Miot HA, Kurokawa CS, Marques ME, Marques SA. Immunology of paracoccidioidomycosis. *An Bras Dermatol.* 2011;86:516-24. doi: 10.1590/s0365-05962011000300014.
9. Ferreira Rocha L, de Araújo Torres D. Acute paracoccidioidomycosis in a 40-year-old man: a case report and literature review. *Mycopathologia.* 2017;182:1095-1099. doi: 10.1007/s11046-017-0196-7.
10. Marques SA. Paracoccidioidomycosis: epidemiological, clinical, diagnostic and treatment up-dating. *An Bras Dermatol.* 2013;88:700-11. doi: 10.1590/abd1806-4841.20132463.
11. Marques SA, Lastória JC, Camargo RM, Marques ME. Paracoccidioidomycosis: acute-subacute clinical form, juvenile type. *An Bras Dermatol.* 2016;91:384-6. doi: 10.1590/abd1806-4841.20164953.
12. Lima TB, Domingues MA, Caramori CA, Silva GF, Oliveira CV, Yamashiro FD, et al. Pancreatic paracoccidioidomycosis simulating malignant neoplasia: case report. *World J Gastroenterol.* 2013;19:5750-3. doi: 10.3748/wjg.v19.i34.5750.
13. Prado FL, Prado R, Gontijo CC, Freitas RM, Pereira MC, Paula IB, et al. Lymphoabdominal paracoccidioidomycosis simulating primary neoplasia of the biliary tract. *Mycopathologia.* 2005;160:25-8. doi: 10.1007/s11046-005-2670-x.
14. Moreto TC, Marques MEA, de Oliveira MLSC, Moris DV, de Carvalho LR, Mendes RP. Accuracy of routine diagnostic tests used in paracoccidioidomycosis patients at a university hospital. *Trans R Soc Trop Med Hyg.* 2011;105:473-i:10.1016/j.trstmh.2011.03.001.
15. Elder DE. *Lever's Histopathology of the Skin.* 10th ed. Philadelphia: Wolters Kluwer Health; 2011.
16. Neves AR, Mamoni RL, Rossi CL, de Camargo ZP, Blotta MH. Negative immunodiffusion test results obtained with sera of paracoccidioidomycosis patients may be related to low-avidity immunoglobulin G2 antibodies directed against carbohydrate epitopes. *Clin Diagn Lab Immunol.* 2003;10:802-7. doi: 10.1128/CDLI.10.5.802-807.2003.