

Extending agminated blue nevus in an immunosuppressed patient: a case report

Nevus azul agminado extensivo em paciente imunossuprimido: relato do caso

Ana C. Martín-Zamora^{1*} , Eugenie Arguedas-Gourzong¹, and Marcela Campos-Hidalgo²

¹Department of Dermatology; ²Department of Pathology, Hospital México, University of Costa Rica, San José, Costa Rica

Abstract

Agminated blue nevi compose a rare subtype of blue nevi with an uncertain behavior. Progression in size has been documented in certain patients. Dermatologists should be aware of this special kind of nevi, and follow-up is recommended when progression is detected.

Keywords: Blue. Nevi. Dermatoscopy. Immunosuppression.

Resumo

Os nevos azuis agitados compõem um subtipo raro de nevos azuis com comportamento incerto. A progressão no tamanho foi documentada em certos pacientes. Os dermatologistas devem estar cientes desse tipo especial de nevo e o acompanhamento é recomendado quando for detetada progressão.

Palavras-chave: Azul. Nevos. Dermatoscopia. Imunossupressão.

*Correspondence:

Ana C. Martín-Zamora

E-mail: acamilamartin@gmail.com

2795-501X / © 2024 Portuguese Society of Dermatology and Venereology. Published by Permanyer. This is an open access article under the CC BY-NC-ND license (<http://creativecommons.org/licenses/by-nc-nd/4.0/>).

Received: 24-07-2024

Accepted: 14-10-2024

DOI: 10.24875/PJDV.2400063

Available online: 21-03-2025

Port J Dermatol and Venereol. 2025;83(1):44-47

www.portuguesejournalofdermatology.com

Introduction

Blue nevi are benign melanocytic lesions formed by accumulation and differentiation of melanocytic cells in the dermis, caused by failure of adequate melanocytic migration from the neural crest into the dermal–epidermal junction. They are characterized by a blue-gray color, secondary to the deep location of the melanin pigment¹. These lesions are usually solitary, but can sometimes be grouped in an agminated pattern, first described by Upshaw in 1947². Agminated blue nevi are formed by a cluster of bluish-pigmented flat or raised lesions in a well-defined area of ≤ 10 cm³. They are quite rare, with only a few cases reported in the literature. Because of their infrequency, exact behavior and prognosis are still uncertain. We report the case of a patient with an extensive agminated blue nevus and review the literature on this subject.

Case report

A 64-year-old female patient was referred to the dermatology clinic for evaluation of an extensive pigmented lesion on her posterior left arm. Her medical history was notable for systemic lupus erythematosus (SLE) since her early twenties, currently using azathioprine 100 mg daily, prednisolone 5 mg daily, and methotrexate 10 mg weekly PO. The patient indicated the lesion was present since birth; however, she noticed progressive growth in size since puberty and new pigmented papules inside the main lesion. Family history of skin cancer was negative.

On physical examination, the patient had an 8 × 7 cm bluish plaque on her posterior left arm filled by multiple isolated maculopapular lesions of blue and dark brown colors, with different sizes and forms. (Fig. 1). Dermatoscopy revealed light brown patches with round dark brown and blue structures with a homogeneous pattern (Fig. 2).

An elliptical incisional biopsy was performed. Histopathologic examination revealed intradermal islands of spindle cells with little pigment and a focal nodular downgrowth into the hypodermis mixed with melanophages. No atypia, mitoses, or necrosis was found. (Fig. 3). Clinical and histopathologic findings were consistent with the diagnosis of an agminated blue nevus with common and cellular blue nevus components.

The patient is currently being followed up in the dermatology clinic for the last three years, with periodic checkups and evaluation of the lesion. Besides a 1 cm growth, the lesion has not undergone other significant changes.



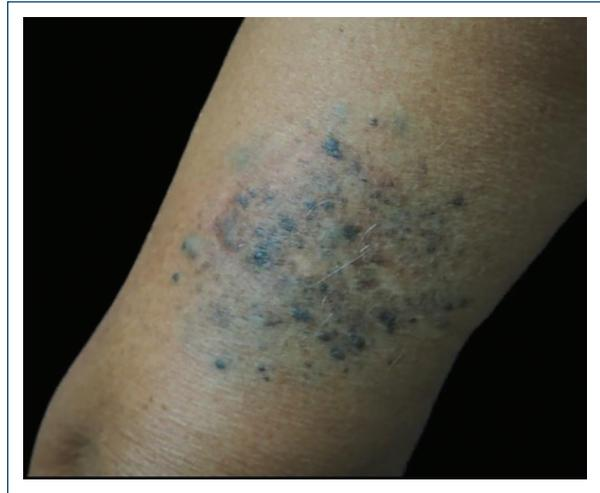

Figure 1. Plaque on posterior left arm filled by multiple maculopapular lesions of blue and dark brown colors, with different sizes and forms.

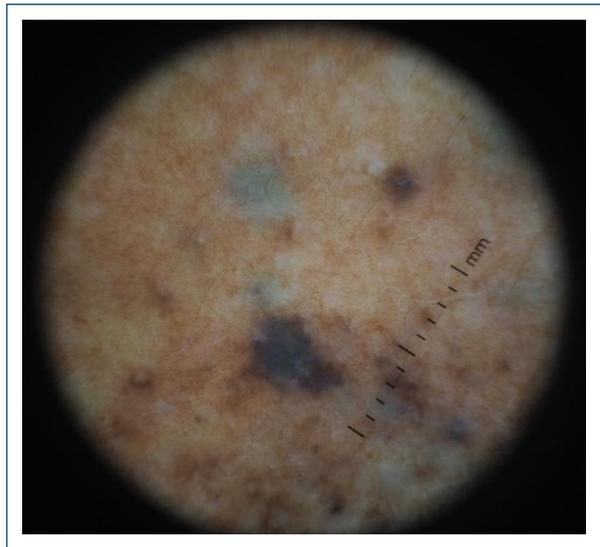

Figure 2. Dermatoscopy shows light brown patches and round dark brown and blue structures with a homogeneous pattern.

Conclusion

There are three types of solitary blue nevi: common, cellular, and combined. Unusual variants of grouped blue nevi have also been described⁴. Agminated blue nevi represent a rare entity with an unclear incidence and pathogenesis. Cutaneous trauma was originally proposed as a predisposing factor after a case report of a cluster of blue nevi appearing after a severe sunburn⁵;

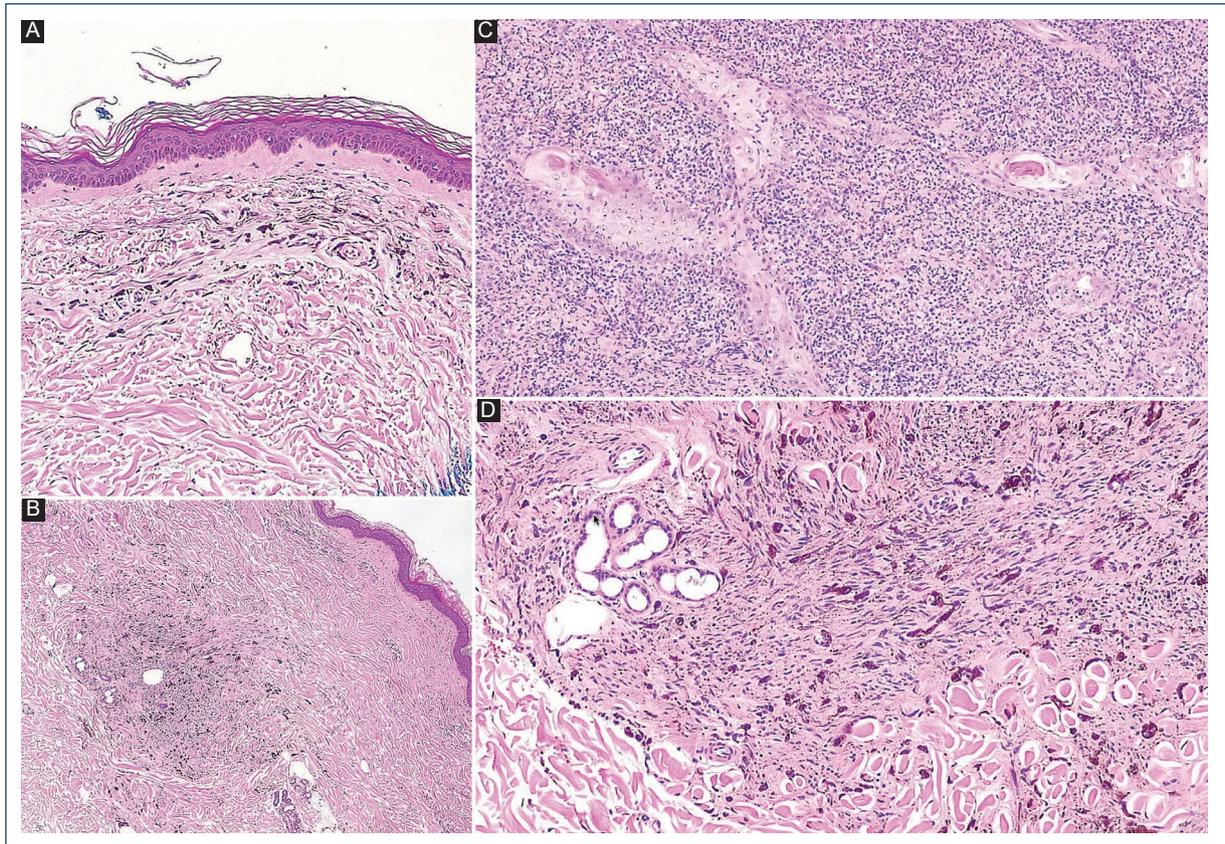

Figure 3. Histopathology with superficial (A) and deep (B, C, D) intradermal ovoid and dendritic cells with little pigment, both isolated and clustered within islands. These cells show no atypia, mitosis, or necrosis.

however, since then, most reported cases have had no associated cutaneous injury. In contrast to isolated blue nevi, agminated forms appear to be more commonly congenital or manifesting at earlier ages in life⁴. They have no predilection for specific body sites and have been documented on the face, trunk, extremities, and genitalia^{3,4}.

Somatic mutations in GNAQ and GNA11 are frequent in blue nevi, appearing in more than > 80% of cases⁵. These mutations produce a constitutive activity of heterotrimeric G proteins, which permanently activate the Ras signaling pathway, implicated in the regulation of cell proliferation. A case report in a patient with an agminated blue nevus and genetic profiling revealed a mutation in GNAQ⁴, indicating these mutations may also be prevalent in this variant.

Dermoscopic findings appear to be similar to those of common blue nevi. A review of the reported cases demonstrated a structureless homogeneous pattern to be the prevailing finding³. One case report also described linear pigmented structures appearing as “darker sulci”⁵. Our patient’s dermoscopy revealed

consistent findings, with dark brown and bluish structures with a homogeneous pattern.

Differential diagnosis of this entity includes agminated intradermal Spitz nevus combined with speckled lentiginous nevus, malignant blue nevi, and even melanoma, reason why histopathologic examination is usually recommended⁶. Microscopic findings in agminated blue nevi consist of proliferation of melanocytic cells in the upper and deeper dermis. Most reported cases showed elements consistent with common blue nevi, with dermal pigmented spindle-shaped dendritic melanocytes and a branching network of dendritic processes. A few cases have also documented a cellular blue nevi-type component, exhibiting a biphasic appearance with classic blue nevi features and cellular areas composed of spindled to oval melanocytes with clear or finely pigmented cytoplasm^{3,5}, such as in our case.

Recent data suggest that blue nevi tend to remain stable throughout the years⁷. There are some cases however that tend to have an expanding nature, documented mostly on the cellular blue nevi subtype. Progression to melanoma is also more common in cellular blue nevi⁸.

Even though the exact nature and prognosis of agminated blue nevi have not been defined, malignant melanoma arising in these lesions has been documented⁹. A case report of a changing agminated blue nevi in a patient with dermatomyositis has been documented, suggesting a potential role for immunosuppression in this progression¹⁰. This is comparable to our patient's immunosuppressive treatment and the behavior of her lesion.

Agminated blue nevi represent a rare subtype of blue nevi. Most of the few reported cases have exhibited a benign course; however, there is no validated evidence of the benign course. We report this case of an agminated blue nevus in a patient with systemic lupus erythematosus and immunosuppressive treatment. Because of ongoing changes within the lesion and uncertainty of behavior in this pathology, our patient remains in follow-up with periodic examinations.

Funding

None.

Conflicts of interest

None.

Ethical considerations

Protection of humans and animals. The authors declare that no experiments involving humans or animals were conducted for this research.

Confidentiality, informed consent, and ethical approval. The authors have followed their institution's confidentiality protocols, obtained informed consent from patients, and received approval from the Ethics Committee. The SAGER guidelines were followed according to the nature of the study.

Declaration on the use of artificial intelligence. The authors declare that no generative artificial intelligence was used in the writing of this manuscript.

References

1. Murali R, McCarthy SW, Scolyer RA. Blue nevi and related lesions: a review highlighting atypical and newly described variants, distinguishing features and diagnostic pitfalls. *Adv Anat Pathol.* 2009; 16(6):365-82.
2. Upshaw BY, Ghormley RK, Montgomery H. Extensive blue nevus of jadassohn-tièche; report of a case. *Surgery.* 1947 Nov;22(5):761-5.
3. Zembowicz A. Blue nevi and related tumors. *Clin Lab Med.* 2017;37(3):401-15.
4. Eichenfield DZ, Cotter D, Thorson J, Hinds B, Sun BK. Agminated blue nevus with A GNAQ mutation: a case report and review of the literature. *J Cutan Pathol.* 2019;46(2):130-3.
5. Rodríguez-Jiménez P, Mayor-Sanabria F, Rütten A, Fraga J, LlamasVelasco M. Agminated blue nevus: GNAQ mutations and beyond. *nevus azul agminado, mutaciones en GNAQ y más allá.* 2021; 112(1):95-7.
6. Pizzichetta MA, Soyer HP, Massone C, Cerroni L. Clinical and dermoscopic features of agminated blue nevus. *Arch Dermatol.* 2007; 143(9):1225-6.
7. Alamon-Reig F, Combalia M, Albero-González R, Alòs L, Carrera C, PuigButillé JA, et al. Analysis of dermoscopic changes of blue nevi on digital follow-up: a 21-year retrospective cohort study. *J Eur Acad Dermatol Venereol.* 2023 May;37(5):914-21.
8. Borgenvik TL, Karlsvik TM, Ray S, Fawzy M, James N. Blue nevus-like and blue nevus-associated melanoma: a comprehensive review of the literature. *ANZ J Surg.* 2017;87(5):345-9.
9. Sanada S, Higaki K, Torii Y, Higashi T, Yamaguchi R, Nakamura Y, et al. Malignant melanoma arising in a plaque-type blue nevus. *Pathol Int.* 2012 Nov;62(11):749-53.
10. Chen T, Kurwa HA, Trotter MJ, Haber RM. Agminated blue nevi in a patient with dermatomyositis. *J Am Acad Dermatol.* 2013;68(2):e52-3.